Recurrent and Subacute Intestinal Obstruction and Ileocecal Stricture due to Endometriosis: Case Series

Sumaira Siddiqui¹, Saba Siddiqui²

How to cite this article:

Sumaira Siddiqui, Saba Siddiqui/Recurrent and Subacute Intestinal Obstruction and Ileocecal Stricture due to Endometriosis: Case Series/Indian Journal of Pathology: Research and Practice 2023;12(1) 23–27.

Abstract

Gastrointestinal involvement of endometriosis has been found in 6%- 10% of reproductive age group women and exclusive localization on the ileum is very rare (1%-7%). Endometriosis is characterized by the presence of endometrial tissue consisting of glands and/or stroma located outside the uterus. When the terminal ileum is affected by endometriosis, the entity distinction from other diseases of the ileocecal region is dicult in terms of clinical presentation, symptomatology and radiological appearance. Histological assessment after resection of the involved small bowel segment in the three patients shows a final diagnosis of ileal endometriosis with confirmation by Immunohistochemistry which shows ER, PR and CD10 positive.

Keyword: endometriosis; ileum

INTRODUCTION

Endometriosis is a painful chronic disease occurring in 6 to 10% of reproductive age group women.¹⁻³ In previous data prevalence of endometriosis is 1%-20% in asymptomatic women, 10%-25% in infertile patients and 60%-70% in women with chronic pelvic pain.⁴ No high-precision

E-mail: drsabasahmad@gmail.com

Received on: 07.12.2022

Accepted on: 25.01.2023

© Red Flower Publication Pvt. Ltd.

imaging test for ileal endometriosis. Diagnosis of ileal endometriosis is usually made incidentally during surgery for other endometriosis sites or following direct complications of ileal involvement: bowel obstruction, ileocecal intussusception or perforation.⁵ Endometriosis can be divided into intra and extraperitoneal sites. Order of frequency in decreasing pattern is as follows the intra-peritoneal locations include ovaries (30%), uterosacral and large ligaments (18%-24%), fallopian tubes (20%), pelvic peritoneum, pouch of Douglas, and gastrointestinal (GI) tract.Extraperitoneal locations include cervical portio (0.5%), vagina and rectovaginal septum, round ligament and inguinal hernia sac (0.3%-0.6%), navel (1%), abdominal scars after gynaecological surgery (1.5%) and caesarian section (0.5%). Endometriosis rarely affects extra-abdominal organs such as the lungs, urinary system, skin and the central nervous system.⁶⁻⁹ Gastrointestinal involvement of endometriosis is found most commonly in the

Author Affiliation: ¹Fellowship, Department of Surgical and Transplant Pathology, Asian Institute of Gastroenterology, Somajiguda, Hyderabad-500082, Andhra Pradesh, India, ²Consultant, Department of Obstetrician and Gynecologist, B.C.M. Hospital Khairabad, Sitapur-261131, Uttar Pradesh, India.

Corresponding Author: Saba Siddiqui, Consultant, Department of Obstetrician and Gynecologist, B.C.M. Hospital Khairabad, Sitapur-261131, Uttar Pradesh, India.

sigmoid colon, rectum and terminal ileum in 3%– 37% of women.¹⁰

CASE REPORT

24

A 27 year old patient come to visit hospital with a complaint of abdominal pain for since 1 week associated with vomiting and diarrhea. Mantoux test is positive and suspecting Koch's disease. A colonoscopic biopsy done from terminal ileum shows nonspecific inflammation. Ultrasoundabdomen shows no significant

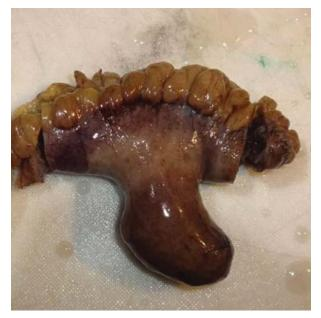

Fig. 1A: Gross Image, Sitricture Measuring 1 cm in length.

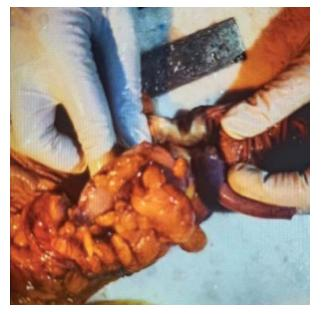

Fig. 1C: Gross Image, Multiple stricture each measuring 0.8 to 1.2 cm

abnormality. All investigation is within normal limit at that time. Same patient come to visit after 5 month with the colicky abdominal pain since 2 days.X ray abdomen showed dilated small bowel loops with multiple air fluid levels. She was admitted for further management.

CT abdomen showed marked clumping of proximal-mild ileal loops in the midline lower abdomen and upper pelvis causing dilatation of distal jejunal and proximal ileal loops short segment of closed loop bowel obstruction. Immediately surgery was planned.

GROSS: Received a segment of ileum measuring 13 cm with attached appendix measuring 3.5 cm in length. A stricture is identified measuring 1 cm in length at a distance of 1.5 cm from distal resected end and 10.5 cm from proximal resected end. (Figure 1A)

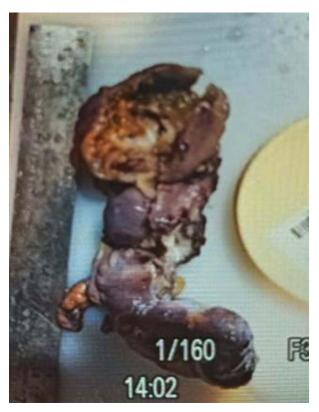

Fig. 1B: Gross Image, Grey White lesions in Ileocaecal region

Microscopy show benign stricture with focal fibromuscularisation of submucosa. Focal thickening of muscularis along with foci of endometrial gland surrounded by endometrial stroma. Features are suggestive of endometriosis. Focally adjacent intestinal wall also show foci of endometriosis. [Figure 2A]

Indian Journal of Pathology: Research and Practice / Volume 12 Number 1/January- March 2023

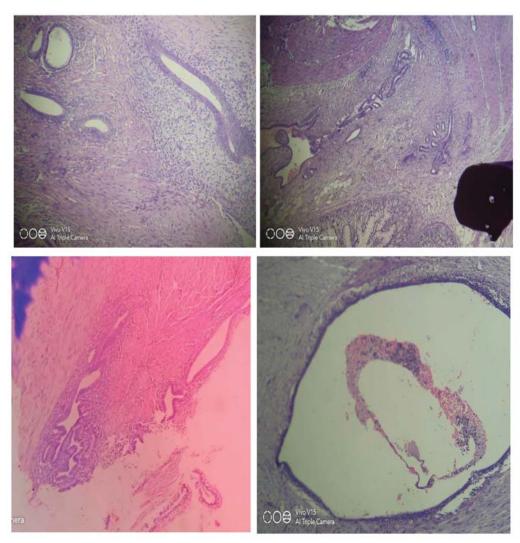

Fig. 2: Microscopy image (H& E) - focal thickening of muscularis along with foci of endometrical glands surrounded by endometrical stroma. 2A 2B 2C 2D $\,$

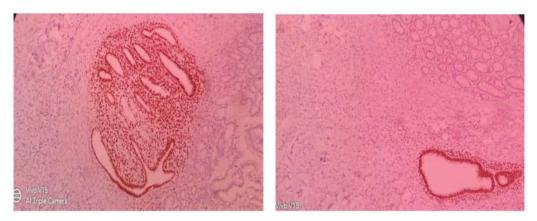

Fig. 2: IHC Image -show ER and PR nuclear positivity in endometrical cells.

Immunohistochemistry was performed with ER, PR, CD10, CDX-2 and Ki-67. ER and PR show nuclear positivity in endometrial epithelial cell and

CD 10 show cytoplasmic positivity in endometrial stromal cells and Ki-67 is 5 %. So IHC favours endometriosis.

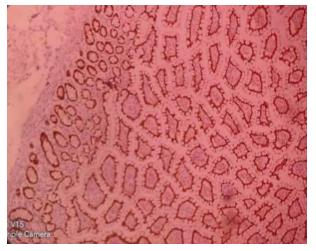

Fig. 3: CDX-2 Nuclear positive in intestinal epithelium

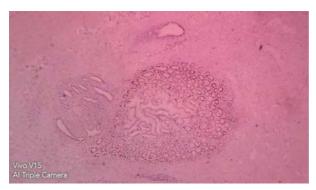

Fig. 3: Ki-67% positivity-5%

Second Patient 45 year female presented with diffuse abdominal colicky pain for since 10 days associated with vomiting. No history of GI bleeds loss of appetite or loss of weight. All investigation within normal limit. CECT abdomen shows 3.8x2.8cm mass lesion in the right iliac fossa at terminal ileum. Intra operative findings are tumor present near IC junction puckering present? NET? GIST.

Grossly received right hemicolectomy measuring 30 cm in length a circumscribed grey white lesion identified in IC junction measuring 3x2.8x2.5cm. [Refer figure 1B] Microscopy shows feature of ileal endometriosis with foci of endometrial glands and stroma in muscularis propia.[Refer 2B] IHC shows ER, PR and CD10 positivity.

Third case 30 year female present with complaints of pain abdomen, multiple episodes of non- bilious vomiting during morning. No history of loose stools. Other physical and systemic examinations were normal. Mild leucocytosis seen. CECT abdomen shows distal small bowel stricture. Received an ileocecal resection specimen measuring 13 cm in length. External surface shows multiple strictures varying in sizes from 0.8 to 1.2 cm [Refer

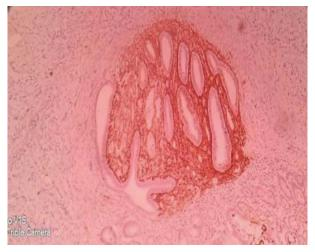

Fig. 3: CD 10 cytoplasmic positive in endometrial stromal cells

1C]. Microscopy reveal foci of endometriosis in muscularis propia [Refer 2C, 2D] IHC reveal ER,PR and CD10 positivity.

DISCUSSION

Endometriosis is a common disease of unknown etiology. Sampson's retrograde menstruation theory is the most widely accepted theory for the pathogenesis of endometriosis. Endometrial tissue refluxes through the fallopian tubes, implanting on the serosal surface of abdominal and pelvic organs which commonly occurs during menstruation. However, many other theories and factors, immunological, genetic and familial, could be involved in thepathogenesis of this disease.¹⁰ If endometriosis involves the small and large intestines it leads to acute and chronic symptomology of diseases. Many mimickers of the disease is present. Clinical differential diagnosis of endometriosis includes diverticulitis, appendicitis, Crohn's disease, tubo ovarian abcess, ileocaecal Koch's, irritable bowel syndrome, carcinoma and lymphoma. Small bowel involvement is seen in 5-18% of patients of intestinal endometriosis but nodular endometriosis involving the entire wall of the terminal ileum and resulting in complete obstruction is extremely rare.^{11,13}

Usually patients of GI endometriosis present with relapsing bouts of abdominal pain, abdominal distention, tenesmus, constipationanddiarrhea and infertility. Rectal bleeding and pain during defecation may also occur⁴ Microscopically endometriotic foci were composed of aggregates of small, often widely spaced endometrioid glands embedded within a variable amount of endometrial stroma. Localized fibrosis of the bowel wall, strictures, and small or large bowel obstruction occur if endometriosis infiltrates the muscularis propria.⁴ Immunohistochemically, CD10 positivity indicates endometrial stroma is a strong marker of endometriosis and can be used in the dierential diagnosis.¹²

Exact diagnosis of cases with no symptoms is very difficult before surgery, and ultrasound, CT, and magnetic resonance imaging (MRI) may be of limited benefit. Endoscopic biopsies usually yield insufficient tissue for a definitive pathologic diagnosis as endometriosis involves the deep layers of the bowel wall. Diagnostic laparoscopy is the gold standard in detecting lesions.¹¹ Histopathological examination remains a gold standard for diagnosis. Pathologist plays a key role in diagnosis of endometriosis especially in women of reproductive age group. Awareness of this entity is very important and put as differential diagnosis always in reproductive age group who presented with vague gastrointestinal symptoms.

In most cases surgery is the choice of treatment for intestinal endometriosis. For pateint without symptoms of obstruction, hormone therapy with danazol or gonadotrophin-releasing hormone (GnRH) analogs may be considered,while medical therapy is only a temporary treatment.⁴ Symptoms improve with medical therapy but not resolved completely and relapse occur after cessation of medical therapy and have many side effects.¹⁴ Womenpresent with pain, bleeding, changes in bowel habits and acute intestinal obstruction surgical treatment should be indicated with resection of small bowel segment.⁴

REFERENCES

- Mehmood S, Zhao S, Ain Q, Van Dellen J, Beggan C. Endometriosis of the Small Bowel: A Diagnostic Enigma. Cureus. 2021 Jun 8;13(6).
- Zepeda MR, Win SK. A Rare Case of Endometriosis of the Small Bowel. Case reports in pathology. 2021 May 8;2021.
- 3. Keane TE, Peel AL. Endometrioma. An intra-

abdominal troublemaker. Dis Colon Rectum 1990; 33: 963-965

- De Ceglie A, Bilardi C, Blanchi S, Picasso M, Di Muzio M, Trimarchi A, Conio M. Acute small bowel obstruction caused by endometriosis: a case report and review of the literature. World journal of gastroenterology: WJG. 2008 Jun 7;14(21):3430.
- 5. Bacalbasa N, Balescu I, Filipescu A. Ileocecal obstruction due to endometriosis–A case report and literature review. in vivo. 2017 Sep 1;31(5):999-1002.
- 6. Alabbas H, Awidah T, Alhallaq O, Babiker T. Small bowel endometriosis; a case report and review of literature. Annals of Medicine and Surgery. 2019 Nov;47:24.
- Terro JJ, Jammoul KM, Lakkis RS, Al Raishouni MA, Mneimneh M, Abtar HK. Ileocecal endometriosis mimicking Crohn's disease and causing acute small bowel obstruction: A case report and review of literature. Int J Case Rep Images. 2020;11(1).
- 8. Foulon A, Pichois R, Sabbagh C, Fumery M. Bowel endometriosis mimicking crohn disease. Inflammatory Bowel Diseases. 2021 Mar;27(3):e26-7.
- Chiaffarino F, Cipriani S, Ricci E, Roncella E, Mauri PA, Parazzini F, Vercellini P. Endometriosis and inflammatory bowel disease: A systematic review of the literature. European Journal of Obstetrics & Gynecology and Reproductive Biology. 2020 Sep 1;252:246-51.
- Zepeda MR, Win SK. A Rare Case of Endometriosis of the Small Bowel. Case reports in pathology. 2021 May 8;2021
- 11. Syed ImtiyazHussain, Gulshan Akhter, Baba Iqbal Khaliq and Ruby reshi. Ileocecal endometriosis presenting as intestinal obstruction . International Journal of Current Research 2016;8:34161-34163.
- 12. Karaman K, Pala EE, Bayol U, Akman O, Olmez M, Unluoglu S, Ozturk S. Endometriosis of the terminal ileum: a diagnostic dilemma. Case Reports in pathology. 2012 Jan 1;2012.
- 13. Bacanakgil BH, Güngör ES, Kaban I, İlhan G, Sarı S. Intestinal endometriosis: Clinical reflections.
- Habib N, Centini G, Lazzeri L, Amoruso N, El Khoury L, Zupi E, Afors K. Bowel endometriosis: current perspectives on diagnosis and treatment. International journal of women's health. 2020;12:35.

