Unravelling the Knots between Uncontrolled Diabetes, Corticosteroids and SARS-CoV-2 in the Rising Incidence of "Deadlier" Mucormycosis

Sonal Jain

Abstract

The second wave of COVID-19 in early 2021 has caused havoc across the globe and despite a bit flattening curve of SARS-CoV-2 cases in India, another fatal complication known as CAM created chaos in the whole country. An alarmingly high increase in the number of cases led to the healthcare infrastructure inadequacy due to excessive demand for hospital beds, drugs, oxygen, and vaccines. The rhino-orbital-cerebral form is the most common clinical presentation observed. A complex interplay between uncontrolled blood glucose, unjudicial use of corticosteroids and SARS-CoV-2 infection has to an upsurge in CAM cases. The majority of these cases had diabetes as predisposing comorbidity and corticosteroids were administered to treat COVID-19. Probable pathologic mechanisms may involve immunological and inflammatory processes. Diabetes, together with COVID-19 induces systemic immunological alterations, leading to decreased immunity and an augmented risk of secondary infections. Prolonged use of high-dose corticosteroids acts as another risk factor for CAM. The hypoxic conditions in COVID-19, uncontrolled diabetes, steroid-induced hyperglycemia, DKA, and increased ferritin levels due to SARS-CoV-2 mediated

Author's Affiliation: Senior Consultant, Medical Affairs (Content and Communications), Mumbai, Maharashtra 400051, India.

Corresponding Author: Sonal Jain, Senior Consultant, Medical Affairs (Content and Communications), Mumbai, Maharashtra 400051, India.

E-mail: Sjain.77@rediffmail.com Received on: 30.01.2021 Accepted on: 28.02.2022 immunosuppression provide a perfect environment for the Mucorales spores germination in these patients. The recommended treatment strategies mainly include surgical debridement and antifungal therapy using Amphotericin B and selected azoles. Several clinical guidelines focusing on Indian patients have been proposed for accurate diagnosis of infection, identifying clinical presentation, understanding the pathogenesis mechanisms, and tracking the disease course for rapid management of the disease.

Keywords: COVID-19 associated mucormycosis; Corticosteroids; Diabetic ketoacidosis; Diabetes mellitus; Ferritin; Rhino-orbital-cerebral mucormycosis.

Introduction

India has been one of the most impacted countries in the world with the second wave of COVID-19. According to the recent estimates, the number of cases reached a maximum number of somewhat greater than 4 lakhs on May 7, 2021, and a decline was observed after that. Despite a reduction in the number of new cases, India still accounted for around 34% of the deaths worldwide during the third week of May 2021.¹

Despite that further worsening of the SARS-CoV-2 infection has not been observed, and the infection curve is a bit flattened in India, another danger which India has confronted is in the form of COVID-19 Associated Mucormycosis (CAM). Mucormycosis (MCR) is a rare but life-threatening fungal disease caused by Mucorales fungi (*Rhizopus oryzae, Rhizomucor pusillus, Apophysomyces variabilis and Lichtheimia corymbifera*). The threat is bursting at alarming rates throughout India and raising

health concerns across the globe. This rare, but life-threatening fungal infection has accounted for 41,512 cases and 3,554 fatalities from May 5-July 12, 2021. The Central Government of India has declared a mucormycosis epidemic on May 10, 2021, owing to the preponderance of cases that occurred during active SARS-CoV-2 outbreaks in India.²

The rhino-orbital-cerebral mucormycosis (ROCM) is the most common type of mucormycosis which occurs when the vulnerable hosts inhale the spores into the paranasal sinuses.^{3,4} The angioinvasion and vascular thrombosis results in tissue necrosis, often as a late symptom, and is considered as the hallmark of mucormycosis infection. The global case fatality of mucormycosis is 46%.³ The co-morbidities such as poorly controlled type 2 diabetes mellitus (DM), hypertension and other cardiac diseases act as independent risk factors for both severe COVID-19 and MCR.⁵

Another critical factor playing role in the emerging cases of mucormycosis is the unjustified use of corticosteroids to treat severe/critical SARS-CoV-2 infection.⁵ The second wave of COVID-19 has resulted in an abrupt increase in the incidence of mucormycosis in India, with a minimum of 14,872 reported cases on May 28, 2021.⁶

Uncontrolled Diabetes as an Independent Risk Factor for COVID-19 Associated Rhino-orbitalcerebral Mucormycosis (ROCM)

Pathophysiology of Rhino-orbital-cerebral Mucormycosis (ROCM)

Uncontrolled diabetes mellitus and the immunocompromised state of an individual are major risk factors for the rare but fatal rhino-orbitalcerebral mucormycosis (ROCM) fungal infection. Roughly 70% of the cases demonstrate diabetic ketoacidosis (DKA) events. The nose and paranasal sinuses are often origin points of the clinical condition but subsequently, the infection spreads to the orbital areas also. The pathogenesis includes the destruction of the adjacent bone and soft tissue due to vascular thrombosis leading to tissue infarction by the infiltrating fungus; this can involve the brain later which can have fatal complications.7 The corticosteroids cause immunosuppression which together with diabetic microangiopathy and peripheral microthrombi in COVID-19 creates an ideal environment for mucormycosis progression.³

In the hyperglycemic state, several mechanisms can alter the normal immunologic response of the body to the infection such as stimulation of fungal propagation, decrease in chemotaxis and phagocytic efficiency, facilitating the fungus to flourish in an acid-rich environment. There is an increased risk of mucormycosis in DKA patients caused by *Rhizopus oryzae* because of the production of the ketoreductase enzyme in these organisms, enabling them to consume the patient's ketone bodies.⁷ The hypoxic conditions in COVID-19, uncontrolled diabetes, steroidinduced hyperglycemia, metabolic acidosis, DKA,

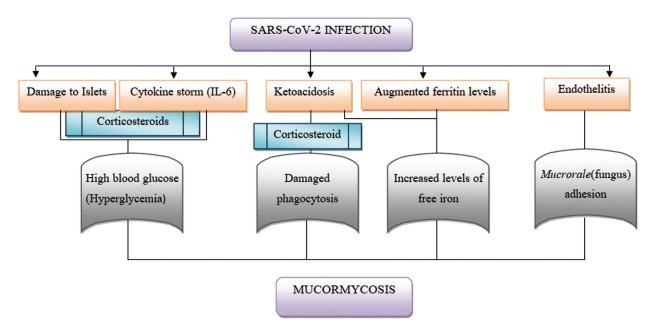

Fig. 1: Probable causative mechanisms for Mucormycosis in SARS-CoV-2 infection⁸ (Adapted from Pal R et al. Mycoses. 2021; 00:1-8).

augmented ferritin levels and reduced phagocytic activity of white blood cells (WBC) due to SARS-CoV-2 mediated immunosuppression provide a perfect locale for the Mucorales spores to germinate in people with COVID-19 (Fig. 1).⁸

Even though both innate and adaptive immune responses get stimulated as a result of fungal invasion into the host tissues but hyperglycemia causes a fault in the innate immune system which consequently leads to decreased phagocytosis and inhibits neutrophil migration and chemotaxis. DKA increases the likelihood of developing mucormycosis by 50% than without DKA and ROCM is generally always associated with DKA. Furthermore, ketone bodies (beta-hydroxybutyrate) increase the availability of free iron due to their high pH. This high pH and increased availability of free iron create an ideal zone for fungal growth in a vulnerable host. The expression of GRP78 (Glucose Regulator Protein 78) in endothelium and fungal spore coating protein family (CotH3) is also increased at a physiological concentration of ketone bodies.9

Hyperglycemia can also increase the risk of mucormycosis by several other mechanisms even if DKA is not present. These include: (i) weakens phagocytosis and chemotaxis by neutrophils, (ii) blockade of the action of iron sequestrating proteins, (iii) increase of GRP78 and CotH3 fungal protein (iv) by impairing the oxidative and nonoxidative pathways.⁹

Moreover, clinical studies have also demonstrated that besides poor glycemic control, the management requires extremely high doses of insulin in COVID-19 patients. The probable explanation for transitory elevated glucose levels is connected to insulin resistance due to the upregulation of inflammatory cytokines during infection.¹⁰

Exploring the correlation between uncontrolled diabetes and mucormycosis in SARS-CoV-2 infection: Evidence-based insights

As the cases of mucormycosis showed a steep rise, which necessitated clinicians and researchers to dig deep for associated pathogenetic mechanisms and risk factors. Worldwide, several systematic reviews and observational studies have been conducted since then that have established that poor glycemic control acts as an independent risk factor for the development of mucormycosis in COVID-19 infection.

The majority of the evidence-based data revealed that a remarkably high proportion of patients with

clinical presentation of mucormycosis included in the research studies had uncontrolled DM.

In a literature review conducted between December 2019-April 2021, on a total of 41 mucormycosis cases (83% (N=34) males with a median age of 55 years) obtained from individual case reports or case series, the glycemic condition was available for 35 cases and 94% of these cases (33/35) had DM with a mean glycosylated hemoglobin (HbA1c) of 10%. Moreover, 71% (29/41) of the cases were reported from India. A total of 44% (8/18) of the DM patients had diabetic ketoacidosis (DKA). The clinical presentation was rhino-orbital and ROCM which is distinctive of MCR seen in diabetic patients. These results point that DM acts as a risk factor for MCR in COVID-19 patients with high morbidity and mortality. The patients with COVID-19 are prone to DKA similar to the other severe infections⁵ and SARS CoV causes acute diabetes and DKA by damaging pancreatic islets.9 There occurs a downregulation of angiotensin-converting enzyme 2 (ACE 2) receptors in pancreatic islets, together with increased insulin resistance owing to cytokine storm leading to what is called as the "diabetogenic state" in SARS-CoV-2 infection. Consequently, intensification of the ACE (Angiotensin converting enzyme) \rightarrow Angiotensin II \rightarrow AT1 receptor axis with the considerable weakening of ACE→Angiotensin *II*→*Mas receptor axis* is observed.¹¹

Similarly, а retrospective, interventional institutional cohort study conducted at Regional Institute of Ophthalmology, Ahmedabad, Gujarat, India from September 2020 to mid-March 2021 on a total of 31 patients (mean age 56.3 years) with biopsyproven mucormycosis established a correlation between uncontrolled DM and rhino-orbital mucormycosis in COVID-19 patients. Overall, 96.7% (N=30/31 patients had DM with 61.2% COVID-19 positivity (N=19/31). Uncontrolled type II DM was seen in 93.5% of patients (N=29/31), and one patient had uncontrolled type I DM (N=1/31). The average HbA1c level observed was 7.57mmol/mol. The commonest clinical presentation was a diminution of vision (<6/60) in 80.64% of patients followed by ophthalmoplegia in 77.4% of patients. Other forms of clinical presentations were intracranial extension in the form of cerebral involvement, internal carotid artery thrombosis, and cavernous sinus thrombosis in 22.58%, 6.45% and 3.22% of patients, respectively. Only three deaths were observed of which only one, a 71-year-old diabetic male with positive COVID-19 history showed ROCM as clinical presentation. The main cause of death was

DKA with multiple organ failure. The presence of cerebral involvement and a HbA1c level of ≥ 8 mmol/mol were found to be significant predictors of 75-day mortality (*P* ≤ 0.05).¹²

Another systematic literature search of case reports/case series across the globe and in India was conducted in the electronic database of PubMed and Google Scholar from start until May 13, 2021. The articles were searched for confirmed and suspected cases of mucormycosis and a total of 101 cases of mucormycosis (95 confirmed and 6 suspected) in people with confirmed (RT-PCR diagnosis) COVID-19 were extracted. The majority of cases were reported from India (81.2%) with only 18.8% of cases from other parts of the world (8.9% from the USA and 3.1% from Iran and roughly 7% from the rest of the world). The pooled data analysis revealed a preponderance of the male gender with mucormycosis (78.9%), both in active (59.4%) or recovered (40.6%) COVID-19 patients. Hyperglycemia either due to pre-existing DM or new-onset hyperglycemia or DKA was the solitary most important risk factor in the majority of cases (83.3%) of mucormycosis in COVID-19 patients. Further, pre-existing DM constituted for 80% of cases, while associated DKA accounted for approximately 15% of patients with mucormycosis and COVID-19. The nose and sinus involvement was observed in maximum cases (88.9%), followed by rhino-orbital mucormycosis (56.7%) and ROCM type (22.2%). On the whole, mortality was noted in 30.7% of the cases.¹³

another recent systematic review, using In PubMed, Scopus and Google Scholar databases till 14 May 2021 and conducted on a total of 30 case reports/case series, pooling data retrieved from 99 patients with CAM again revealed DM as a major risk factor for mucormycosis. The majority of the cases were reported from India (72%) with male gender preponderance (78%) and DM (85%). A previous history of SARS-CoV-2 infection was present in 37% of patients with mucormycosis and the symptoms developed after an initial recovery. A median time interval of 15 days was observed between COVID-19 diagnosis and the first evidence of mucormycosis infection or CAM diagnosis. Rhino-orbital mucormycosis was most common (42%), followed by ROCM (24%). The mortality rate was 34% and adjunct surgery was associated with better clinical outcomes (P < 0.001).⁸

The findings of the Collaborative OPAI-IJO Study on Mucormycosis in COVID-19 (COSMIC), Report 1 Indian study were consistent with all the previously discussed studies. It was a retrospective, observational study conducted on 2826 patients in India from January 1, 2020 to May 26, 2021 and DM was reported to be a major risk factor in COVID-19 associated ROCM. The mean age of patients was 51.9 years and 71% were males; DM was present in 78% of all patients. Most of the cases (56%) showed onset of symptoms of ROCM within 14 days after COVID-19 diagnosis, where as 44% showed delayed onset beyond 14 days. The orbit involvement was seen in 72% of patients, with stage 3c (bilateral orbit involvement) constituting the (27%).¹⁴

Unjudicial Use of Corticosteroids is An Important Predisposing Risk Factor in the Development of COVID-19 Associated Mucormycosis (CAM).

Corticosteroid Use and Pathogenesis of Mucormycosis: What's the link?

Another critical risk factor predisposing COVID-19 patients to mucormycosis infections and worsening of hyperglycemia is the inappropriate use of systemic corticosteroids and antiviral agents for the treatment of COVID-19. An increased incidence of mucormycosis infections has been observed in COVID-19 patients administered with corticosteroids during treatment.² Corticosteroids and immunosuppressive agents act as risk factors and prolonged high dose of corticosteroids augments the risk to angioinvasive mucormycosis infection. Corticosteroid intake often leads to uncontrolled hyperglycemia and precipitation of DKA. Low pH due to acidosis in DKA acts as a fertile environment for Mucorales spore germination (Fig. 2). Other mechanisms of pathogenesis due to steroid use include:

- 1. Reduction in the phagocytic activity of WBC.¹³
- 2. Damage to bronchoalveolar macrophages migration, ingestion, and phagolysosome fusion.¹³

Do Corticosteroids Augment Risk of CAM?: Evidence-based insights

One classical example is the rampant use of the parenteral dexamethasone (a glucocorticoid) which has been reported as a major risk factor for the development of mucormycosis. Glucocorticoid-induced immunosuppression, hyperglycemia and lymphopenia are contributing factors in the pathogenesis of mucormycosis. A systematic review conducted on 30 case reports/ case series has reported that in 85% of CAM cases, glucocorticoid was administered for the management of COVID-19.⁸ Similar findings have been reported in several other studies wherein the use of corticosteroids for the management of COVID-19 was observed in 88% cases (N=41)⁵, 76. 3% cases (N=101)¹³, and 61.2% cases (N=31)¹², respectively where N is the total number of patients.

In the COSMIC study, 87% of the patients were treated with systemic corticosteroids either oral and/or intravenous (IV) of which 21% were administered for more than 10 days. A total of 78% received IV corticosteroids; the common ones were methylprednisolone (51%) and dexamethasone (48%) for a median duration of six days. Oral corticosteroids were administered in 64% for a median duration of eight days. The use of corticosteroids was directly correlated with an increased proportion to the severity of COVID-19. Among 2029 patients who were hospitalized, a high proportion of patients were administered with corticosteroids; 80% of those who did not require oxygen, 93% of those who required oxygen by prongs/mask, 99% of those who required highpressure non-invasive ventilation, and 97% of those on mechanical ventilation. Amongst nondiabetic patients, 89% received corticosteroids. One interesting finding of this study was that even though 43% of patients did not require oxygen support during the treatment of COVID-19 but a majority of them had DM and received corticosteroids indicating that contaminated oxygen might not be the impelling factor for infection.¹⁴

The use of high-dose corticosteroids in patients with COVID-19 disease necessitates assessment. One study showed that sticking to the use of low-dose corticosteroid (methylprednisolone in a dose of 1 mg/kg/day not more than 40 mg twice a day for a maximum of 3 days) and good glycemic control (blood glucose level between 140 and 180 mg/dl through the admission in the intensive care unit (ICU) followed along with minimum use of other immunomodulatory drugs such as monoclonal antibodies) were critical factors in contracting no mucormycosis infection among 1027 ICU patients regardless that 40% had DM and corticosteroids were used in 89% of these patients.¹⁶

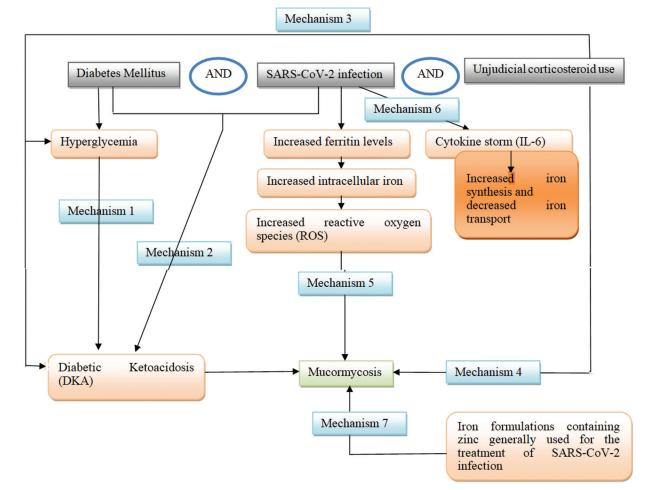

Fig. 2: Complex inter-relationships between hyperglycemia and unjudicial steroid use in the pathogenesis of mucormycosis in COVID-19.¹⁵

The Viral Modulation of Iron Homeostasis and Iron Overload

The modulation of iron homeostasis and claiming of host iron is one of the most important virulent characters of Mucorales. *Invitro* studies have demonstrated a direct correlation between the growth curve of *Rhizopus* and the availability of free iron in the serum.⁸ The poor growth of R. *oryzae* in iron-deficient medium explains the importance of iron in the growth and metabolism of Mucorales.¹³ Therefore, in humans, the sequestration of serum iron by its binding to iron storage proteins like transferrin and ferritin thus making free iron unavailable to pathogens, constitutes an important defense mechanism against Mucorales.⁸

Dysregulation of iron homeostasis and iron overload is a prominent factor in the pathogenesis of SARS-CoV-2.13 During active infection, there occurs an interaction between the viral particle and hemoglobin molecule through the angiotensin converting enzyme 2(ACE2) and CD147 receptors leading to viral endocytosis through the spike protein(a protein on the viral surface SARS-CoV-2).17 Consequently, this enables a cascade of events causing dysfunctional hemoglobin, hemolysis, accumulation of heme and reduced oxygen transportation. Hyperferritinemia (increased serum ferritin) occurs due to macrophage activation and increased Interleukin-6 (IL-6) secretion which is a clinical marker of acute inflammation. Ferritin is responsible for iron storage, thereby protecting the cells from excessive free iron and its toxic effects.¹⁸ Furthermore, this excessive free iron leads to oxidative stress [production of reactive oxygen species (ROS)] and lipoperoxidation of cell membranes.17

This ROS-mediated endothelial damage catalyzed by the available free iron and ferritin leads to diffuse inflammation of endothelium called 'Endothelitis'.^{17,19} The existing condition deteriorates in a complex mechanism including the hepcidin mimetic effects of SARS-CoV-2 by using its spike proteins to invade the cytoplasm. This causes the dysregulation of iron metabolism following hyperferritinemia and ferroptosis.²⁰

Key recommendations from National and International Guidelines for the Antifungal Therapy in the Management of CAM in India.^{18,} 21-27

Guideline	Antifungal treatment for CAM
AIIMS ²¹	Amphotericin B
	Posaconazole
CIDS ²²	Amphotericin-B deoxycholate » 1 mg/kg/day IV, 4–6 weeks
	Liposomal Amphotericin B » 5 mg/kg/day IV, 4-6 weeks
	Isavuconazole IV/oral
	» 200 mg three times a day for 2 days
	» Followed by 200 mg once daily, 4–6 weeks
	Posaconazole IV/Tab
	 300 mg two times a day for 1day Followed by 300 mg once daily, 4.6 weeks
	» Followed by 300 mg once daily, 4–6 weeks
DGHS-India ²³	Liposomal Amphotericin-B » 5 mg/kg body weight
	 » High dose (10 mg/kg), if the CNS is involved
	Step down therapy:
	Posaconazole oral, delayed-release » 300 mg two times a day for day 1
	 » Followed by 300 mg daily
	Isavuconazole oral
	» 200 mg three times a day for 2 days
	» Followed by 200 mg daily
ECMM/ ISHAM ¹⁸	First-line treatment
	 » Liposomal Amphotericin B(strongl recommended)
	» 5 mg/kg/day in 200 ml 5% dextrose; 2- hours infusion for 3-6 weeks
	Azoles, posaconazole and isavuconazole are
	effective Consider itraconazole <i>only</i> if other treatment
	are unavailable
	» 200 mg/kg/day for 3-6 weeks
	» To be considered in patients with diabetes
	» Avoid in case of haematological malignance
FISF ²⁴	Liposomal Amphotericin-B(preferred) » 5 mg/kg/day in 200 cc 5% dextrose; 2- hours infusion
	» 10 mg/kg/day (a high dosage), if the brai isinvolved
	Amphotericin B deoxycholate
	• 1 mg/kg/day in 5% dextrose; 6–8 hour infusion
	Alternative agents for the patients intoleran
	to Amphotericin B • Posaconazole tablet
	 rosaconazole tablet » 300 mg two times a day for the first an
	second day
	 » Followed by 300 mg once daily • Isayuconazolo tablet
	 Isavuconazole tablet 200 mg thrice daily for 2 days
	» 200 mg thrice daily for 2 days» Followed by 200 mg once a day
	If polyene or the 2 azoles are not available
	then Itraconazole
	» 200 mg three times a day for 3-6 week
	with food

ICMR ²⁵	 Amphotericin B infusion (infuse with normal saline IV before drug infusion) Antifungal therapy for a minimum of 4–6 weeks. 	Central Nerv General of European Cor the Internatio	
IMA ²⁶	 First-line treatment Liposomal Amphotericin-B (preferred) » 5 mg/kg/day in 200 cc 5% dextrose; 2-3 hours infusion. » 7.5-10 mg/kg/day (a high dosage), if brain isinvolved. 	Mycology; FI ICMR: Indian Indian Medi WHO: World	
	 Injection Amphotericin-B Deoxycholate 1 mg/kg/day in 5% dextrose; 6–8 hours infusion. Premedication to avoid infusion reaction: Nonsteroidal anti-inflammatory drugs and/or diphenhydramine or acetaminophen with diphenhydramine or hydrocortisone, normal saline pre-infusion (500–1,000 ml). Injection Amphotericin-B Lipid Complex 5 mg/kg/day 	Conclusion CAM has em human specie locus of this fa type 2 DM, un SARS-CoV-2 of mucormyco Medical Rese for the scree	
	Second-line treatment: Azoles Posaconazole delayed-release tablet > 300 mg twice daily on day 1 > Followed by 300 mg once daily with food Isavuconazole tablet > 200 mg thrice daily on days 1 and 2 > Followed by 200 mg once a day	of mucormyc infection. Seve treatment stra Liposomal An 5mg/kg body CNS involven	
WHO, South- East	 Liposomal Amphotericin-B (preferred) Azoles: Posaconazole and Isavuconazole 	The use of Right time wit	
Asia: India ²⁷ Code Mucor ²⁸	Immediate induction therapy Liposomal Amphotericin B (5–10 mg/kg body weight) with strict metabolic control On contraindication of Amphotericin B: • Isavuconazole IV.	and the monit key fundame CAM cases. T asymptomatic self-medicatio	
	 » 200 mg three times a day for the first 2 days » 200 mg once daily from day 3 • Posaconazole IV » 300 mg two times a day on day 1 » 300 mg once daily from day 2 Continue induction therapy for at least 4 weeks • IV Amphotericin B (5-10 mg/kg body weight) • Step down therapy for 3-6 months: • Isavuconazole oral » 200 mg three times a day for the first 2 days » 200 mg once daily from day 3 • Posaconazole oral » 300 mg two times a day on day 1 » 300 mg once daily from day 2 	The future of how precisely and achieved stepwise appr organizations combat the pa lives again. <i>Conflict of inter</i> <i>Source of Fund</i> References 1. WHO. CO May 25, 20 source/co weekly_ep ownload=	
	surgical debridement (including	2. Hagen A	

extensive surgical debridement also). AIIMS: All India Institute of Medical Sciences; CIDS: Clinical Infectious Disease Society; CNS: vous System; DGHS: Directorate Health Services; ECMM/ISHAM: federation of Medical Mycology and nal Society for Human and Animal SF: Fungal Infection Study Forum; Council for Medical Research; IMA: cal Association; IV: Intravenous; Health Organization.

erged as an alarming threat to the es worldwide with India being the tal disease. The triage of uncontrolled njudicious use of corticosteroids and has resulted in the rising incidence osis disease. The Indian Council of arch (ICMR) has issued guidelines ming, diagnosis, and management osis in patients with SARS-CoV-2 eral Indian states have implemented ategies for the disease rapidly and mphotericin B in an initial dose of weight (10 mg/kg body wt in case of nent) is the treatment of choice.²⁹

corticosteroids based on 3 R's (at th Right dose and for Right duration) toring of blood glucose levels are the ntals to minimize the incidence of The use of steroids is not advised in and mild COVID-19 cases. Moreover, n with steroids must be avoided.²⁹

of the pandemic and CAM depends on the managements goals are designed across the globe. A continuous and oach must be taken by all the medical throughout the world and in India to ndemic to bring normalcy to human

rest: None *ing:* None

- VID-19 Weekly Epidemiological Update. 21. https://www.who.int/ docs/defaultronaviruse/situation-reports/20210525_ pi_update_41.pdf ?sfvrsn=d602902c_6&d true (Accessed May 28, 2021).
- Hagen A.COVID-19-Associated Mucormycosis: Triple Threat of the Pandemic. American Society for Microbiology. July 15, 2021. https://asm. org/Articles/2021/July/COVID-19-Associated-Mucormycosis-Triple-Threat-of

- 16
- 3. Werthman-Ehrenreich A. Mucormycosis with orbital compartment syndrome in a patient with COVID-19. Am J Emerg Med.2021 42: 264.e5–264. e8.https://doi.org/10.1016/j.ajem.2020.09.032.
- 4. Cox G. Mucormycosis. Uptodate- July 2020. [Google Scholar]).
- John TM, Jacob CN, Kontoyiannis DP. When Uncontrolled Diabetes Mellitus and Severe COVID-19 Converge: The Perfect Storm for Mucormycosis. J Fungi (Basel). 2021 ; 7(4):298. doi: 10.3390/jof7040298.
- Singh P. Black fungus: here is a list of states with highest number of mucormycosis cases. Hindustan Times. May 21, 2021. https://www. hindustantimes.com/india-news/black-fungusstates-with-highest-number-of-mucormycosiscases-101621559394002.html (Accessed May 28, 2021).
- Fouad YA, Abdelaziz TT, Askoura A, Saleh MI, Mahmoud MS, Ashour DM and, Ashour MM. Spike in Rhino-Orbital-Cerebral, Mucormycosis Cases Presenting to a Tertiary Care Center During the COVID-19 Pandemic. Front. Med. 2021;8:645270. doi: 10.3389/fmed.2021.645270.
- Pal R, Singh B, Bhadada SK, et al. COVID-19associated mucormycosis: An updated systematic review of literature. Mycoses. 2021;00:1–8. https:// doi.org/10.1111/myc.13338.
- Sahu RK, Salem-Bekhit MM, Bhattacharjee B, et al. Mucormycosis in Indian COVID-19 Patients: Insight into Its Patho-Genesis, Clinical Manifestation, and Management Strategies. Antibiotics (Basel). 2021; 10 (9):1079.
- Muniangi-Muhitu H, Akalestou E, Salem V, Misra S, Oliver NS and Rutter GA. Covid-19 and Diabetes: A Complex Bidirectional Relationship. Front. Endocrinol. 2020; 11:582936. doi: 10.3389/ fendo.2020.582936.
- Verdecchia P, Cavallini C, Spanevello A, Angeli F. The pivotal link between ACE2 deficiency and SARS-CoV- 2 infection. Eur J Intern Med. 2020; 76:14-20. doi:10.1016/j.ejim.2020.04.037.
- 12. Ravani SA, Agrawal GA, Leuva PA, Modi PH, Amin KD. Rise of the phoenix: Mucormycosis in COVID-19 times. Indian J Ophthalmol. 2021; 69: 1563-8.
- Singh AK, Singh R, Joshi SR, Misra A. Mucormycosis in COVID-19: A systematic review of cases reported worldwide and in India. Diabetes & Metabolic Syndrome: Clinical Research & Reviews.2021; doi:https://doi.org/10.1016/j.dsx.2021.05.019.
- 14. Sen M, Honavar SG, Bansal R, Sengupta S, Rao R, Kim U etal. Members of the Collaborative OPAI-IJO Study on Mucormycosis in COVID-19 (COSMIC) Study Group. Epidemiology, clinical profile, management, and outcome of COVID-19-associated rhino-orbital-cerebral mucormycosis in 2826 patients in India Collaborative OPAI-IJO

Study on Mucormycosis in COVID-19 (COSMIC), Report 1. Indian J Ophthalmol. 2021; 69(7):1670-1692. doi: 10.4103/ijo.IJO_1565_21.

- 15. Post COVID Tsunami of Black Fungus (Mucorrmycosis) Available at URL: https:// cmeindia.in/post-covid- tsunami-of-black-fungusmucormycosis/ CME India Repository. May 10 2021. (Accessed on August 8, 2021).
- Mulakavalupil B, Vaity C, Joshi S, Misra A, Pandit RA. Absence of Case of Mucormycosis (March 2020-May 2021) under strict protocol driven management care in a COVID-19 specific tertiary care intensive care unit. Diabetes Metab Syndr. 2021;15(4):102169. doi: 10.1016/j.dsx.2021.06.006.
- 17. Cavezzi A, Troiani E, Corrao S. COVID-19: hemoglobin, iron, and hypoxia beyond inflammation. A narrative review. Clin Pract. 2020;10(2):1271. doi:10.4081/cp.2020.1271.
- Aranjani JM, Manuel A, Abdul Razack HI, Mathew ST. COVID-19-associated mucormycosis: Evidencebased critical review of an emerging infection burden during the pandemic's second wave in India. PLoS Negl Trop Dis. 2021;15(11):e0009921. Published 2021 Nov 18. doi:10.1371/journal. pntd.0009921.
- Varga Z, Flammer AJ, Steiger P, et al. Endothelial cell infection and endotheliitis in COVID-19. Lancet. 2020;395 (10234):1417-1418. doi:10.1016/ S0140-6736(20)30937-5.
- 20. Ehsani S. COVID-19 and iron dysregulation: distant sequence similarity between hepcidin and the novel coronavirus spike glycoprotein. Biol Direct. 2020; 15: 19. doi.org/10.1186/s13062-020-00275-2.
- 21. AIIMS. COVID-19 infection and rhino-orbitocerebral mucromycosis: Treatment organisation & guidance. 2021 May 18. All India Institute of Medical Sciences, New Delhi. Available from: https://covid. aiims.edu/mucormycosis-in-covid-19/ (Accessed on January 3, 2022).
- CIDS. Diagnosis and management of COVID-19 associated mucormycosis (CAM): Fact sheet from CIDS. Clinical Infectious Disease Society. Available from: http://www.cidsindia.org/pdf/covid-19/ Mucormycosis-Fact-Sheet.pdf (Accessed on January 3, 2022).
- 23. DGHS. Guideline for management of mucormycosis in COVID-19 patients. Directorate General of Health Services, Ministry of Health & Family Welfare, Government of India. Available from: https:// dghs.gov.in/WriteReadData/News/.20210517111 9301555988MucormycosismanagementinCovid-19. pdf (Accessed on January 3, 2022).
- 24. FISF. COVID-19 associated mucormycosis (CAM). 2021 May 20. Fungal Infection Study Forum. Available from: http://www.fisftrust.org/ covid-19/Asscoiated-Mucormycosis/ (Accessed on January 3, 2022).
- 25. ICMR. Screening, diagnosis & management of

Indian Journal of Medical & Health Sciences / Volume 9, Number 1 / January - June 2022

mucormycosis: Evidence based advisory in the time of COVID-19. 2021 May 9. Advisory Experts and National Task Force for COVID-19, Indian Council of Medical Research, Department of Health Research, Ministry of Health and Family Welfare, Government of India. Available from: https://www.icmr.gov.in/pdf/covid/techdoc/ Mucormycosis_Advisory_from_ICMR_In_ COVID19_time.pdf (Accessed on January 3, 2022).

- 26. IMA. Mucormycosis: guidelines for the diagnosis and management. Indian Medical Association Head Quarters. Available from: https://www. ima-india.org/ima/pdfdata/Mucormycosis%20 Guidelines%20for%20the%20diagnosis%20and%20 Management.pdf. (Accessed on January 3, 2022).
- 27. WHO. Key facts: Mucormycosis. World Health Organization, South-East Asia:India [Internet].

Available from: https://www.who.int/india/ emergencies/coronavirus-disease-(covid-19)/ mucormycosis (Accessed on January 3, 2022).

- 28. Honavar SG. Code Mucor: Guidelines for the diagnosis, staging and management of rhinoorbitocerebral mucormycosis in the setting of COVID-19. Indian J Ophthalmol. 2021; 69(6):1361–5. https://doi.org/10.4103/ijo.IJO_1165_21
- 29. Directorate General of Health Services, MoHFW, GOI Comprehensive Guidelines for Management of COVID-19 patients. COVID-19 Management: Managing Mucormycosis guide box. May, 2021. https://www.dghs.gov.in/WriteReadData/News /202105270436027770348ComprehensiveGuidelin esforManagementofCOVID-1927May2021DteGHS. pdf (Accessed on January 3, 2022).