# Pathological Study of Percutaneous Image Guided Biopsy of Vertebral and Paravertebral Lesions; Our Experience

### Chaitra B<sup>1</sup>, Inuganti Venkata Renuka<sup>2</sup>, Kasula Lakshmi<sup>3</sup>, Potti Ramya<sup>4</sup>, Vaddatti Tejeswini<sup>5</sup>, Baddula Durgaprasad<sup>6</sup>

#### How to cite this article:

Chaitra B, Inuganti Venkata Renuka, Kasula Lakshmi, et. al. Pathological Study of Percutaneous Image Guided Biopsy of Vertebral and Paravertebral Lesions; Our Experience. Indian J Forensic Med Pathol. 2020;13(3):425–431.

#### Abstract

*Background:* The presence of a spinal lesion whether symptomatic or not, presents a diagnostic challenge and is always a cause for concern. In Indian population common spinal pathologies include tuberculosis and malignancy. We aim to study the spectrum of vertebral and paravertebral lesions, analyse with regard to age, sex, site, pathological diagnosis and evaluate diagnostic utility of percutaneous image guided biopsy.

*Methods:* This was an Institutional Ethics Board approved retrospective study conducted in the Department of Pathology on vertebral and paravertebral biopsy specimens received from January 2014 to September 2019.

*Results:* A total of 152 cases of vertebral and paravertebral lesions were reviewed with age range of 2–80 years and majority of 42 cases among 61–70 years age group. Male predominance with male to female ratio of 1.62:1 was noted. Out of 152 cases, a majority of 62 cases were in lumbar region followed by 59 cases in thoracic region. Paravertebral involvement was noted in 24 cases. Among the 152 cases, 55 cases (36.2%) were non-neoplastic lesions, 84 cases (55.3%) were neoplastic. Among neoplastic lesions secondary deposits (60%) were common followed by primary malignancy (27%) and benign tumours (13%). Most common among, metastasis was Adenocarcinoma; primary malignancy was multiple myeloma; and benign tumour was schwannoma. Tuberculosis was seen in 17 cases and majority involving the thoracic segments.

*Conclusion:* CT guided biopsy is a valuable tool for evaluation of vertebral and paravertebral lesions. Metastatic lesions were common followed by multiple myeloma and schwanoma. Tuberculosis was second common among non neoplastic lesions.

Keywords: Image guided biopsy; Vertebral lesions.

#### Introduction

Vertebral region has a diversity of anatomic structures which challenges both the clinicians and pathologists with a heterogeneous array of

E-mail: ramfeb225@gmail.com

pathologic lesions. Vertebral lesions pertain to tissues of the spine and epidural space which includes vertebrae, meninges, spinal nerve roots and spinal cord.<sup>1</sup> The presence of a spinal lesion whether symptomatic or not, presents a diagnostic challenge and is always a cause for concern.<sup>2</sup>

In Indian population common spinal pathologies include tuberculosis and malignancy. While clinico-radiological diagnosis was considered to be sufficient to start anti-tubercular treatment in earlier days, with modern era of evidence based medicine, it is essential to establish the diagnosis by biopsy.<sup>3</sup>

Authors Affiliation: <sup>1</sup>Associate Professor, <sup>2</sup>Professor and HOD, <sup>34</sup>Assistant Professor, <sup>5</sup>Professor, <sup>6</sup>Post Graduate, Department of Pathology, NRI Medical College and Hospital, Chinakakani, Guntur, Andhra Pradesh, India.

**Corresponding Author: Potti Ramya,** Assistant Professor, Department of Pathology, NRI Medical College and Hospital, Chinakakani, Guntur, Andhra Pradesh, India.

In the process of diagnosing a neoplastic lesion, or excluding a probable malignancy, the most important step is performing a biopsy which can provide an accurate diagnosis. Open biopsy, the traditional and gold standard method that gathers sufficient material for histological and immunohistochemical studies in musculoskeletal system lesions, is considered difficult procedure due to the risk of high complications.<sup>4</sup> Recently percutaneous image guided needle biopsy is more popular as an alternative to open biopsy, as this is a less invasive procedure and proved to have higher accuracy rate.<sup>4</sup>

In the present study, we aim to study the spectrum of vertebral and paravertebral lesions, analyse with regard to age, sex, site, pathological diagnosis and evaluate diagnostic utility of percutaneous image guided biopsy of these lesions.

#### Materials and Methods

This was an Institutional Ethics Board approved retrospective study conducted in the Department of Pathology on vertebral and paravertebral biopsy specimens received from January 2014 to September 2019, in Department of Pathology, NRI Medical College, Chinakakani, Guntur, Andhra Pradesh, India.

All vertebral and paravertebral lesions diagnosed on percutaneous image guided needle biopsies were included in the study. Biopsies with inconclusive diagnosis on histopathological evaluation were noted to calculate diagnostic accuracy of the procedure. Excision biopsies were excluded from the study.

Age, sex, site and histopathological diagnosis were retrieved from the records. These parameters were compared with the available data in the literature.

Frequency of various conditions leading to vertebral and paravertebral pathology were expressed in percentage and tabulated in relation to age, sex, and site.

#### Results

A total of 152 cases of vertebral and paravertebral lesions were reviewed. The age ranged from 2–80 years with a maximum number of 42 cases among 61–70 years age group. Male predominance was noted with male to female ratio of 1.62:1.

Table 1: Distribution of site involved in relation to histopathological diagnosis:

Pathology (n)	Cervical	Thoracic	Lumbar	Sacral
Non neoplastic				
1. Non Specific inflammation (27)	2	9	16	-
2. Tuberculosis (17)	2	11	4	-
3. Degenerative lesions (11)	0	4	7	-
Neoplastic				
1. Primary (34)	5	15	4	10
2. Secondary (50)	6	17	22	5
Myelofibrosis (4)	0	0	4	0
Inconclusive (9)	0	3	5	1
Total (152)	15	59	62	16

Table 2: Frequency and Sex distribution of Vertebral and Paravertebral Lesions:

Histopathological Diagnosis	Number (%)	Male	Female
A. Non Neoplastic	55 (36.2)	31	24
1. Acute/Chronic Non Specific inflammation	27 (17.8)	19	8
2. Tuberculosis	17 (11.2)	4	13
3. Degenerative lesions	11 (7.2)	8	3
B. Neoplastic	84 (55.3)	56	28
I. Primary Benign Lesions:	11 (7.2)	6	5
1. Schwannoma	4 (2.6)	3	1
2. Meningioma	3 (1.9)	1	2
3. Hemangioma	2 (1.3)	1	1
4. Neurofibroma	1 (0.7)	1	-
5. Osteoblastoma	1 (0.7)	-	1
II. Primary Malignant lesions:	23 (15.1)	18	5

Histopathological Diagnosis	Number (%)	Male	Female
1. Myeloma	14 (9.2)	12	2
2. PNET/ Ewings	4 (2.6)	2	2
3. Chordoma	3 (1.9)	2	1
4. Osteosarcoma	1 (0.7)	1	-
5. Chondrosarcoma	1 (0.7)	1	-
III. Secondary Deposits	50 (32.9)	32	18
1. Non Mucin secreting Adenocarcinoma	22 (14.5)	15	7
2. Poorly Differentiated carcinoma	8 (5.3)	6	2
3. Non Hodgkin Lymphoma	6 (3.9)	5	1
4. Mucin secreting Adenocarcinoma	4 (2.6)	1	3
5. Follicular thyroid carcinoma	3 (1.9)	1	2
6. Clear Cell Renal Cell Carcinoma	2 (1.3)	2	-
7. Squamous cell carcinoma	2 (1.3)	1	1
8. Ductal carcinoma (Breast)	1 (0.7)	-	1
9. Anaplastic carcinoma	1 (0.7)	-	1
10. Adenosquamous carcinoma	1 (0.7)	1	-
C. Myelofibrosis	4 (2.6)	4	0
D. Inconclusive	9 (5.9)	3	6
Total	152	94	58

Table 3: Age distribution in relation to histopathological diagnosis.

Age (years)	Non specific inflammation	Tuberculosis	Degenerative	Primary neoplasms	Secondary deposits
0-10	-	-	-	1	-
11-20	1	2	-	2	1
21-30	2	5	2	1	1
31-40	2	-	-	6	3
41-50	7	3	4	6	4
51-60	7	2	2	10	17
61-70	8	4	2	6	20
71-80	-	1	1	2	4
Total	27	17	11	34	50

Out of 152 cases, a majority of 62 cases were in the lumbar region followed by 59 cases in thoracic region among the vertebral lesions. Paravertebral involvement was noted in 24 cases. Among the 152 cases, 55 cases (36.2%) were non-neoplastic lesions, 84 cases (55.3%) were neoplastic, 4 cases showed myelofibrosis and 9 cases were inconclusive. Site wise distribution of all the lesions is shown in Table 1. The frequency and sex distribution of all vertebral and paravertebral lesions are depicted in Table 2. Age distribution among all the lesions is summarized in Table 3.

#### Discussion

A systematic approach is preferred to minimize the diagnostic errors in diagnosing diverse group of vertebral lesions and this can be done by initial clinical and radiological analysis followed by histopathological examination that helps us to arrive at a diagnosis which can help the clinician in making further decision in management of patients.<sup>1</sup>

In the present study among 152 cases of vertebral and paravertebral lesions with different histopathological patterns, maximum number of cases were seen in the age group of 61–70 years which was similar to study done by Aithala JP et. al.,<sup>3</sup> whereas in studies done by Dikondwar AR et. al.<sup>5</sup> and Nithin et. al.<sup>6</sup>, 41–60 years and 21–30 years age group were involved respectively. There was male preponderance in the present study with male to female ratio of 1.6:1 which was correlating with the study done by Dikondwar AR et. al.<sup>5</sup>, in contrast, female predominance was reported by Aithala PJ et. al.<sup>3</sup>

A majority of 62 cases (40.8%) involved the lumbar region, followed by 59 cases (38.8%) in thoracic segments which was in contrast to study done by Dikondwar AR et. al.<sup>5</sup> where thoracic (33.3%) was common followed by lumbar (22%).

Indian Journal of Forensic Medicine and Pathology / Volume 13 Number 3 / July - September 2020

In the present study neoplastic lesions (55.3%) were more common than non-neoplastic lesions (36.2%), similar to study done by Dikondwar AR et. al.<sup>5</sup> Neoplastic lesions were seen predominantly in 51–60 and 61–70 years age groups similar to study done by Hirano K et. al.<sup>7</sup> The neoplastic lesions showed male preponderance which was similar to studies done by Hirano et. al.<sup>7</sup> Feroz I et. al.<sup>11</sup> and Jobanputra GP et. al.<sup>12</sup>

Vertebral tumours were divided into primary tumours which originate from the spine or its adjacent structures and secondary (metastatic) tumours from distant organs spread through haematogenous or lymphatic routes and are located

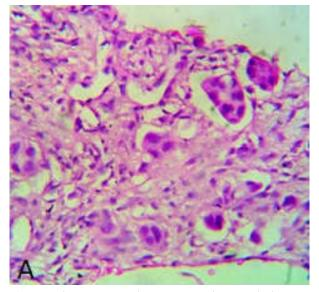

Fig. 1A: Adenocarcinoma deposits in vertebrae in which tumor cells arranged in gland patterns (H&E 400x).

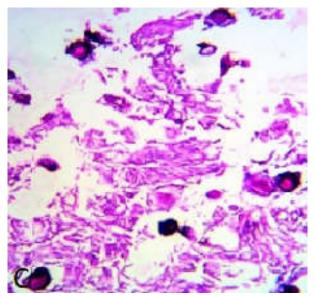

Fig. 1C: Meningioma with predominantly psammomatous calcifications (H&E 100x).

in the spine and its surrounding tissues. As the spine is well vascularized and has close relationship with regional lymphatic and venous drainage systems (especially Batson's venous plexus), it is generally susceptible to metastasis. Metastatic tumours are most common tumours of the spine.<sup>13</sup>

Among the 84 neoplastic lesions in the present study, a majority of 50 cases showed secondary deposits (50/84, 59.5%), followed by primary malignancy (23/84, 27.4%) and least being benign tumours (11/84, 13.1%), whereas in studies done by Dikondwar AR et. al.<sup>5</sup> Nithin et. al.,<sup>6</sup> Hirano K et. al.<sup>7</sup>, Schellinger KA et. al.<sup>8</sup> benign tumours were more common.

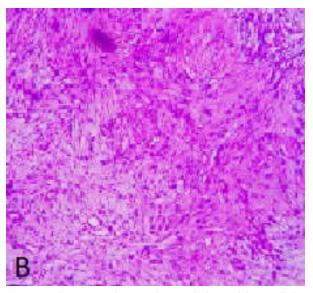

**Fig. 1B:** Schwanoma showing hypercellular and hypocellular areas with focal verucay body (H&E 400x).

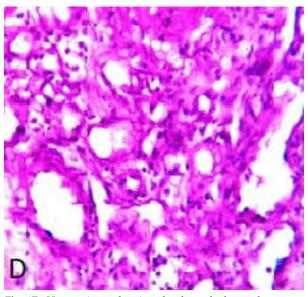

Fig. 1D: Hemangioma showing closely packed vascular spaces with endothelial lining and some showing RBC (H&E 400x).

Indian Journal of Forensic Medicine and Pathology / Volume 13 Number 3 / July - September 2020

Among the 50 cases of secondary deposits in the present study, the age ranged from 11–80 years and maximum number of cases was noted in the 61–70 and 51–60 age group which was similar to study done by Hirano K et. al.<sup>7</sup> and Feroz I et. al.<sup>11</sup> Skeletal metastasis is second only to pulmonary and hepatic metastasis. The most frequently affected segment of skeleton is vertebral column.<sup>15</sup>

The secondary deposits were commonly seen in males and the most common metastasis was Adenocarcinoma (22/50) (Fig. 1A), similar to studies done by Dikondwar AR et. al.<sup>5</sup> and Feroz I et. al.,<sup>11</sup> in contrast to study done by Bhat AR et. al.<sup>16</sup> (24% 16/65) where non Hodgkin lymphoma was most common. In all these cases, the frequently involved site was lumbar level which was similar to study done by Feroz I et. al.<sup>11</sup> whereas in studies done by Dikondwar AR et. al.<sup>5</sup> and Nithin et. al.<sup>6</sup> thoracic level was common.

Primary spinal cord tumours are one of the rarest categories of tumours, representing about 4–16% of all tumours arising from the central nervous system.<sup>17</sup>

Spinal schwanomas account for about 25% of intradural spinal cord tumours in adults.<sup>18</sup> In this study among the 11 benign tumours a majority of 5 were peripheral nerve sheath tumours (5/11,45.5%). These nerve sheath tumours were predominant in males and out of 5 cases, 4 were diagnosed as schwannoma (Fig. 1B) and 1 case was neurofibroma which is consistent with studies done by Dikondwar AR et. al.,<sup>5</sup> Nithin et. al.,<sup>6</sup> Hirano K et. al.<sup>7</sup> and

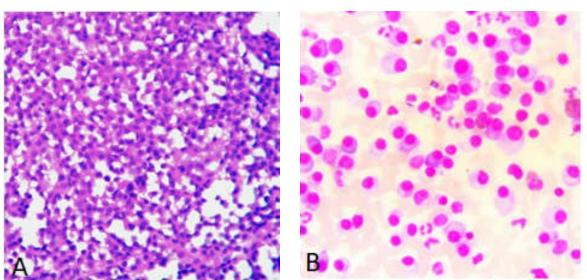

Fig. 2A&B: Multiple myeloma showing sheets of plasma cells having eccentrically placed nucleus with perinuclear hoff (H&E 100x & 400x)

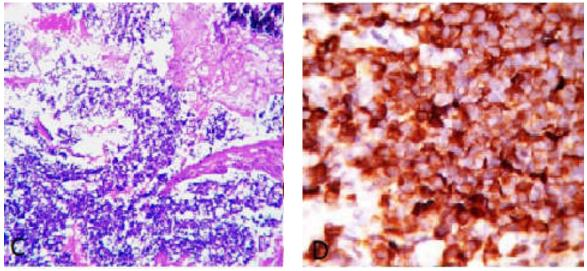

Fig. 2C&D: Peripheral neuroectodermal tumor (PNET) showing sheets of small blue round cells and IHC marker CD 99 showing positivity in cytoplasm of tumor cells (H&E 100x 400x).

Indian Journal of Forensic Medicine and Pathology / Volume 13 Number 3 / July - September 2020

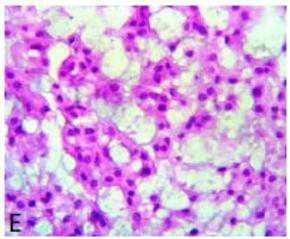

**Fig. 2E:** Chordoma with tumor cells arranged in cords, cells having abundant clear vacuolated cytoplasm (physaliferus cells) (H&E 400x)

Govada N et. al.<sup>19</sup> The frequently involved vertebral level was cervical which is contrast to studies done by Moien P et. al.,<sup>9</sup> Dikondwar AR et. al.,<sup>5</sup> Hirano K et. al.<sup>7</sup> and Govada N et. al.<sup>19</sup> where lumbar, thoracolumbar and lumbosacral were common.

Three cases among 11 benign tumours were Meningioma (27.3%) (Fig. 1C) which was the second common tumour with female preponderance and thoracic segment was frequently involved, similar to studies done by Dikondwar AR et. al. 5, Moien P et. al.,<sup>9</sup> Nithin et. al. 6 and Hirano K et. al.<sup>7</sup> Two cases of hemangioma (Fig. 1D) were diagnosed which were located in thoracic segment similar to study done by Hirano K et. al.<sup>7</sup>

Among the primary malignancies multiple myeloma (14/23 cases, 60.9%) (Fig. 2A&B) was the most common type similar to study done by Feroz I et. al.<sup>11</sup> (12/15 cases) and Bhat AR et. al.<sup>16</sup> (12/22 cases) and in contrast Moein P et. al.<sup>9</sup> reported malignant astrocytomas (5/20 cases) to be more common followed by multiple myeloma (3/20 cases). The second common primary malignancy in this study was PNET/Ewings (4/23 cases) (Figure 2C&D) similar to study done by Bhat AR et. al.<sup>16</sup> (5/22 cases, 22.7%) and in contrast to studies done by Dikondwar AR et. al.<sup>5</sup> and Arora RK et. al.<sup>8</sup> who reported only one case.

There were 3 cases of chordoma (Fig. 2E) in the present study, (2 males and 1 female) similar to study done by Dikondwar AR et. al.<sup>5</sup> All the 3 cases were involving the sacral segments in contrast to lumbar predominance reported by Dikondwar AR et. al.<sup>5</sup> study.

Among the 55 non-neoplastic lesions, 27 cases were of non specific inflammation followed by 17 cases of tuberculosis. Tuberculosis still remains

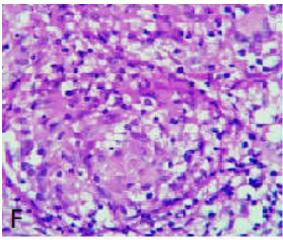

Fig. 2F: Granuloma with langhan giant cell in tuberculosis (H&E 400x)

major public health problem in India. Tubercular meningitis and cerebral tuberculoma are the commonest manifestation of neuro-tuberculosis and involvement of spinal cord compared to that of the brain occurs in the ratio of 1:42.20 This study included 17 cases of tuberculosis (Fig. 2F) which was second common non neoplastic lesion frequently involving the thoracic segments with mean age of 30 years similar to studies done by Dikondwar AR et. al.<sup>5</sup> and Jain AK et. al.<sup>21</sup> Female preponderance was seen which is in contrast to above studies where male predominance was reported.<sup>5,21</sup>

#### Conclusion

CT guided biopsy is a valuable tool for evaluation of vertebral and paravertebral lesions. In our study metastatic lesions were more in number in which adenocarcinoma was common. In primary tumours maximum cases were of multiple myeloma followed by PNET and schwanoma was common in benign tumours. Tuberculosis was second common cause for non neoplastic lesions.

#### References

- 1. Pant I, Chaturvedi S. Spectrum of histopathology in spinal lesions. Astrocyte 2016;2:187–99.
- Kang M, Gupta S, Khandelwal N, Shankar S, Gulati M and Suri S. CT-Guided Fine-Needle Aspiration biopsy of Spinal lesions. Acta Radiologica. 1999;40:474–478.
- Aithala JP. Role of Percutaneous Image Guided Biopsy in Spinal Lesions: Adequacy and Correlation with MRI Findings. J Clin Diagn Res. 2016;10:11–15.

- Gul SB, Polat AV, Bekci T, Selcuk MB. Accuracy of Percutaneous CT-Guided Spine Biopsy and Determinants of Biopsy Success. J Belg Soc Radiol. 2016;100:1–7.
- Dikondwar AR, Dani AA. Spinal space occupying lesions - Pathologic spectrum. J Med Sci Health. 2016;2:24–29.
- Gadgil NM, Chaudhari CS, Margam SR, Mohammed U, Khan U, Kumavat PV, et. al. A clinicopathological study of lesions of spinal cord and its coverings: A tertiary care hospital experience. Ann Pathol Lab Med. 2016;03:148– 156.
- Hirano K, Imagama S, Sato K, Kato F, Yukawa Y, Yoshihara H, et. al. Primary spinal cord tumours: review of 678 surgically treated patients in Japan. A multicenter study. Eur Spine J. 2012;21:2019–2026.
- Arora RK, Kumar R. Spinal tumours:Trends from Northern India. Asian J Neurosurg. 2015;10:291–7.
- 9. Moein P, Behnamfar O, Khalighinejad N, Farajzadegan Z, Fard SA, Razavi M et. al. A 12 year epidemiologic study on primary spinal cord tumours in Isfahan, Iran. J Res Med Sci.2013;18:17–21.
- Debnath H, Rahman MZ, Uddin MK, Rahman ML, Al Hasan S, Mustafa SG, et. al. Types and outcomes of spinal cord tumours: A study of 30 cases attending the Department of Neurosurgery in Chittagong Medical College Hospital, Chittagong. J Chittagong Med Coll Teachers Assoc. 2007;18:11–5.
- 11. Feroz I, Makhdoomi RH, Khursheed N, Shaheen F, Shah P. Utility of computed tomography-guided biopsy in evaluation of metastatic spinal lesions. Asian J Neurosurg. 2018;13:577–84.
- 12. Jobanputra GP, Parikh UR, Goswami HM.

Histopathological study of spinal tumours. Int J Cur Res Rev. 2016;8:1–8.

- 13. Ciftdemir M, Kaya M, Selcuk E, Yalniz E. Tumours of the spine. World J Orthop. 2016;7:109-116.
- Schellinger KA, Propp JM, Villano JL, McCarthy BJ. Descrip-tive epidemiology of primary spinal cord tumours . J Neuroon-col. 2008;87:173–9.
- Gasbarrini A, Cappuccio M, Mirabile L, Bandiera S, Terzi S, Barbanti Bròdano G, et. al. Spinal metastases: Treatment evaluation algorithm. Eur Rev Med Pharmacol Sci. 2004;8:265–74.
- Bhat AR, Kirmani AR, Wani MA, Bhat MH. Incidence, histopathology, and surgical outcome of tumours of spinal cord, nerve roots, meninges, and vertebral column - Data based on single institutional (Sher-i-Kashmir Institute of Medical Sciences) experience. J Neurosci Rural Pract. 2016;7:381–91.
- Jain AK, Singh S, Sinha S, Dhammi IK, Kumar S. Intraspinal tubercular granuloma- an analysis of 17 cases. Indian J Orthop. 2003; 37:12–13.
- Govada N, Chowdary KR, Jeshtadi A, Gollapalli S, Dara K.Spinal nerve sheath tumours: Analysis of 20 cases with review of literature. IntJ Res Health Sci. 2014;2:140–5.
- 19. Tilva BV, Naik KR, Saroja AO, Ghorpade RS. Spinal intramedullary tuberculoma: A rare cause of paraparesis. J Sci Soc 2015;42:123–5.
- Kelly K. Koeller, R. Scott Rosenblum, Alan L. Morrison. Neoplasms of the Spinal Cord and Filum Terminale:Radiologic-Pathologic Correlation. RadioGraphics. 2000; 20:1721– 1749.
- 21. Celli P, Trillò G, Ferrante L. Spinal extradural schwannoma. J Neurosurg Spine. 2005;2: 447–56.

### Indian Journal of Forensic Medicine and Pathology

#### Library Recommendation Form

If you would like to recommend this journal to your library, simply complete the form given below and return it to us. Please type or print the information clearly. We will forward a sample copy to your library, along with this recommendation card.

#### Please send a sample copy to:

Name of Librarian Name of Library Address of Library

#### **Recommended by:**

Your Name/ Title Department Address

#### Dear Librarian,

I would like to recommend that your library subscribe to the Indian Journal of Forensic Medicine and Pathology. I believe the major future uses of the journal for your library would provide:

- 1. Useful information for members of my specialty.
- 2. An excellent research aid.
- 3. An invaluable student resource.

## I have a personal subscription and understand and appreciate the value an institutional subscription would mean to our staff.

Should the journal you're reading right now be a part of your University or institution's library? To have a free sample sent to your librarian, simply fill out and mail this today!

Stock Manager Red Flower Publication Pvt. Ltd. 48/41-42, DSIDC, Pocket-II Mayur Vihar Phase-I Delhi - 110 091(India) Phone: 91-11-79695648, 22754205, 22756995, Cell: +91-9821671871 E-mail: sales@rfppl.co.in