Clinical Evaluation: An Essential Tool for Diagnosis

Shubha V Hegde¹, Khaja Javed Khan²

How to cite this article:

Shubha V Hegde, Khaja Javed Khan/Clinical Evaluation: An Essential Tool for Diagnosis/Indian J Anesth Analg. 2023;10(4)

Abstract

Low back pain is one of the commonest and leading causes of hospital visits, functional limitation and absence from work in the world. Low back pain can occur at any age, but its highest prevalence is in third decade of life. Avascular necrosis of Hip commonly presents at the age of 35-50 years with mean age being 36 years. Presenting complaints of both lumbar spine and hip pathologies are overlapping which include low back pain with associated buttock, groin, anterior thigh, and knee pain. Therefore, identifying the exact pain generator becomes crucial, where clinical evaluation plays a vital role.

Keywords: Low back pain; Hip Osteoarthritis; Sciatica; Clinical Evaluation.

Key Message: Presenting complaints of both lumbar spine and hip pathologies include low back pain with associated buttock, groin, anterior thigh, and, perhaps, knee pain. Since both these conditions are more common in young men, with overlapping symptoms, identifying the exact pain generator becomes crucial where, clinical evaluation plays a vital role.

evaluation.

INTRODUCTION

Low back pain has a numerous potential anatomical pain generators such as nerve roots, myofascial structures, bone, joints, intervertebral discs, and organs within the abdominal cavity.⁴ Apart from the anatomical sources, peripheral and central sensitization also play an important role in

Author's Affiliation: ¹Fellow, Department of Pain Medicine, ²Consultant, Department of Pain Medicine, Alleviate Pain Hospital, Bengaluru 560057, Karnataka, India.

Corresponding Author: Shubha V Hegde, Fellow, Department of Pain Medicine, Alleviate Pain Hospital, Bengaluru 560057, Karnataka, India.

E-mail: hegdeshubha93@gmail.com

Received on: 15.09.2023 **Accepted on:** 10.10.2023

disruption of femoral head which leads to death of bone and bone marrow which extends to subchondral plate.⁷ Causes of Osteonecrosis of Hip can be broadly divided into Idiopathic, traumatic which can occur due to trauma to hip, non-traumatic which includes hemoglobinopathies like sickle cell disease, smoking, collagen vascular disease, hypercoaguable state, long term exposure

chronic Low Back Pain.⁵ Biopsychosocial model is

considered as the dominant model in explaining the cause and prognosis of LBP.⁶ Hence the diagnosis

of Low back pain needs a comprehensive clinical

Osteonecrosis of Hip is caused by vascular

to corticosteroids. Osteonecrosis of Hip also known as Avascular necrosis of Hip commonly presents at the age of 35-50 years with mean age being 36 years.³

Presenting complaints of patients who have both

lumbar spine and hip pathologies include low back pain with associated buttock, groin, anterior thigh, and, perhaps, knee pain. This may be because of the fact that they are dependent on each for their functions. That's the reason why there can be significant relief of low back pain on treating the hip pathology. The pathology of the pathology of the pathology of the pathology.

Osteoarthritis of Hip has the referral pattern of pain to the groin (84%), buttock (76%), anterior thigh (59%), posterior thigh (43%), anterior knee (69%), shin (47%), and calf (29%). Since, presenting complaints overlap, a thorough clinical examination helps in narrowing down to the exact diagnosis.

CASE DESCRIPTION

A 31 year old male patient presented to our out patient department with complaints of low back pain radiating to right lower limb till heel. Pain was continuous, sharp, burning in nature, intensity of pain measured in terms of Numerical Rating Scale which was.⁸ Prolonged sitting (>30 minutes), rising from sitting position, bearing weight on leg, aggravated the pain. Lying down on bed and analgesics (Non-steroidal anti-inflammatory drugs) relieved his pain. Low back pain radiated to right lower limb till heel which was associated with tingling and numbness. History of trauma, that is, fall from bike two years ago, following which patient had no symptoms. After 6 months of fall patient developed these symptoms. Patient had no other co-morbidities or habits.

On examination, patient had an antalgic gait, no muscular atrophy, no scars were found on inspection. Straight Leg Raising test was positive at 40 degrees (Right leg) and at 60 degrees (Left leg). Neurological assessment revealed no abnormality. On performing the FABER (Flexion, Abduction and External rotation) bilaterally, patient was unable to abduct and external rotate the hip joint. Severe spasm of both thigh Adductor muscles was noted. On examining Bilateral hip joint, there was tenderness in the scarpa's triangle, posterior hip joint line, anterior hip joint line. Movements of hip joint in all directions were painful an grossly restricted. There was no neurological deficit elicited. Patient had consulted other doctors previously and was prescribed neuropathic pain medications for 2 months which did not give any significant pain

MRI of Bilateral Hip joint with screening of Lumbo-Sacral spine was suggested (Fig. 1-3) and the report revealed Bilateral Avascular Necrosis

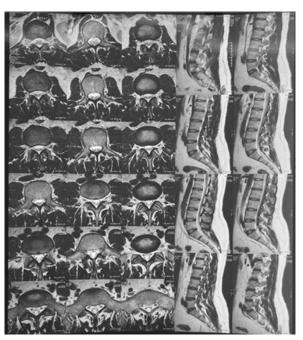

Fig. 1: MRI of Lumbo-Sacral Spine (Lateral view with Axial cuts)

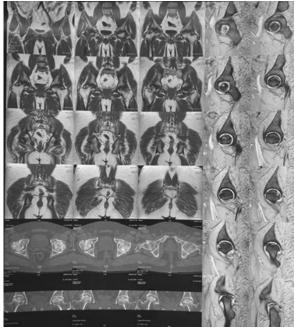

Fig. 2: MRI of Bilateral Hip (Different axial cuts)

of Hip with Osteoarthritic changes in the Hip (Ficat Stage 4) with no significant disc herniation/ evidence of Spinal Canal Stenosis. Hence, we referred the patient to the orthopedic surgeon for further management (Total Hip Replacement).

DISCUSSION

Patient came with a history of low back pain



Fig. 3: MRI of Bilateral Hip (Different axial cuts)

radiating to right lower limb which is of burning type and associated with tingling and numbness. With this history, provisional diagnosis points towards Intervertebral Disc Prolapse at L 4-5 region. But on clinical examination, as there was antalgic gait, severe Adductor muscle spasm, we examined the Hip joint as well along with Spine examination. Often hip pathologies occur in combination with spinal canal stenosis or any other issues associated with low back as hip is a distal link to a proximal problem. Many studies have reported that there was improvement in back pain in patients who underwent Total Hip Replacement.¹²

Avascular necrosis of Hip can occur because of multiple risk factors like trauma to hip, hemoglobinopathies like sickle cell disease, autoimmune disorders like systemic lupus erythematosus, smoking, secondary to alcohol abuse, collagen vascular disease, hypercoaguable state, long term exposure to corticosteroids.8 Most common causes of non traumatic Avascular Necrosis of hip are chronic steroid use and excessive alcohol consumption, which accounts for more than 80 % of cases. Most common traumatic cause is the neck of femur fracture (15% to 50%) or dislocation of the femoral head from acetabulum (10% to 25%).¹³ When trauma occurs, the blood supply to the head of the femur can be easily disrupted because of the injury to vessels as a result of fracture or dislocation, leading to avascular necrosis.13 In our case, the cause might be traumatic, as there is history of fall 2 years back.

Offierski and Mac Nab14, described a term called "Hip - Spine syndrome" in 1983. It can be classified as simple, complex, secondary or misdiagnosed. In simple type, primary source of pain is clear despite of coexistent hip and spine pathology. In complex, even after a thorough physical examination, there is no clear source of pain. Further diagnostic tests or diagnostic injections are required for identifying te source. In secondary Hip-spine syndrome, due to the interdependancy of the pathologies, pain in one region can be secondary to the pathology in the other. In patients with misdiagnosed hipspine syndrome, the primary source of pain is not correctly diagnosed, which may result in inappropriate and expensive treatment. Therefore clinical examination and diagnostic tests play an important role in diagnosing the primary source.

In a study 344 patients with hip osteoarthritis (170 of whom also had Low back pain), conducted by Parvizi *et al.*¹⁵ who underwent Total Hip Arthroplasty, which is the treatment of choice in hip Osteoarthritis and Avascular Necrosis of hip, reported on the resolution of low back pain in 66.4% of the 170 patients in whom it was noted preoperatively. Therefore, Total Hip Arthroplasty is preferred plan of management in our case where the patient had grade 4 Avascular Necrosis of hip as it will even reduce the associated low back pain.

In patients coming with low back pain radiating to lower limbs, a thorough history has to be taken and a detailed clinical examination has to be done of the complaining joint as well as a joint above and below as they are functionally interdependent. To support the provisional diagnosis, diagnostic tests which includes, X-ray, MRI scan, CT scan can be done and diagnostic injections can also be used as one of the diagnostic tools. Therefore, clinical examination plays a vital role in narrowing down to exact diagnosis and avoiding misdiagnosis which may result in inappropriate and expensive treatment.

A Glossary of Terms

LBP - Low Back Pain

FABER - Flexion ABduction External Rotation

MRI - Magnetic Resonance Imaging

CT - Computed Tomography Scan

Acknowledgements: NIL Conflict of Interest: None

REFERENCES

- 1. Andersson GB. Epidemiological features of chronic low back pain. Lancet. 1999;354 (9178):581-585.
- Kopec JA, Sayre EC, Esdaile JM. Predictors of back pain in a general population cohort. Spine (Phila Pa 1976). 2004;29(1):70-78.
- Hsu H, Nallamothu SV. Hip Osteonecrosis. In: Stat Pearls. Treasure Island (FL): StatPearls Publishing; August 8, 2023.
- Manchikanti L, Singh V, Pampati V, et al. Evaluation of the relative contributions of various structures in chronic low back pain [published correction appears in Pain Physician. 2002 Jan;5(1):114]. Pain Physician. 2001;4(4):308-316.
- Julius D, Basbaum AI. Molecular mechanisms of nociception. Nature. 2001;413(6852):203-210.
- Pincus T, Kent P, Bronfort G, Loisel P, Pransky G, Hartvigsen J. Twenty five years with the biopsychosocial model of low back pain is it time to celebrate? A report from the twelfth international forum for primary care research on low back pain. Spine (Phila Pa 1976). 2013;38(24):2118-2123.
- Stevens K, Tao C, Lee SU, et al. Subchondral fractures in osteonecrosis of the femoral head: comparison of radiography, CT, and MR imaging. AJR Am J Roentgenol. 2003;180(2):363-368.
- 8. Iida S, Harada Y, Shimizu K, et al. Correlation

- between bone marrow edema and collapse of the femoral head in steroid induced osteonecrosis. AJR Am J Roentgenol. 2000;174(3):735-743.
- 9. Wainner RS, Whitman JM, Cleland JA, Flynn TW. Regional interdependence: a musculoskeletal examination model whose time has come. J Orthop Sports Phys Ther. 2007;37(11):658-660.
- Lejkowski PM, Poulsen E. Elimination of intermittent chronic low back pain in a recreational golfer following improvement of hip range of motion impairments. J Bodyw Mov Ther. 2013;17(4):448-452.
- 11. FogelGR, Esses SI. Hip spinesyndrome: management of coexisting radiculopathy and arthritis of the lower extremity. Spine J. 2003;3(3):238-241.
- 12. Bohl WR, Steffee AD. Lumbar spinal stenosis. A cause of continued pain and disability in patients after total hip arthroplasty. Spine (Phila Pa 1976). 1979;4(2):168-173.
- 13. Baig SA, Baig MN. Osteonecrosis of the Femoral Head: Etiology, Investigations, and Management. Cureus. 2018;10(8):e3171. Published 2018 Aug 21.
- 14. Offierski CM, MacNab I. Hip spine syndrome. Spine (Phila Pa 1976). 1983;8(3):316-321.
- 15. Parvizi J, Pour AE, Hillibrand A, Goldberg G, Sharkey PF, Rothman RH. Back pain and total hip arthroplasty: a prospective natural history study. Clin Orthop Relat Res. 2010;468(5):1325-1330.