

Medical Emergencies in Dental Office in Prosthodontics

Joshua A¹, Sachin Jacobraj M², Eswaran M A³, Ponsekar Abraham A⁴

How to cite this article:

Joshua A, Sachin Jacobraj M, Eswaran M A, Ponsekar Abraham A, Medical Emergencies in Dental Office in Prosthodontics. Ind J Dent Educ. 2024;17(4):193-204.

Abstract

Medical emergencies, though infrequent, can occur in prosthodontic settings. This review highlights common emergencies like angina, myocardial infarction, cardiac arrest, asthma attacks, hypoglycemia, Addisonian crisis, airway obstruction, anaphylaxis, seizures, and syncope. Effective management of these emergencies requires prompt recognition, timely intervention, and a well-equipped practice. Dental professionals should be trained in basic life support, CPR, and the use of AEDs. A comprehensive emergency protocol, including a well-stocked drug kit, is crucial. Regular training and drills can enhance preparedness and ensure a swift, effective response to medical emergencies, ultimately safeguarding patient safety.

Keywords: Medical Emergencies; Prosthodontics; Emergency Response; Patient Safety; Dental Practice.

Author's Affiliation: ¹Senior Resident, ²Senior Resident, ³Professor, ⁴Professor & Head, Department of Prosthodontics, Thai Moogambigai Dental College and Hospital, DR. M.G.R Educational and Research Institute, Chennai, Tamil Nadu, India.

Corresponding Author: Joshua A, Senior Resident, Department of Prosthodontics, Thai Moogambigai Dental College and Hospital, DR. M.G.R Educational and Research Institute, Chennai, Tamil Nadu, India.

E-mail: donjosejoshua01@gmail.com

Received on: 02.09.2024

Accepted on: 27.11.2024



This work is licensed under a Creative Commons Attribution-NonCommercial-ShareAlike 4.0.

INTRODUCTION

Medical emergencies can occur unexpectedly in any setting, including dental offices, and prosthodontic practices are no exception. These incidents, though infrequent, may arise suddenly due to factors such as patient anxiety, underlying health conditions, or reactions to medications or dental materials.¹ Prosthodontic procedures, often prolonged and sometimes stressful, carry an elevated risk for such emergencies. These situations can range from minor issues like fainting (syncope) to more serious conditions such as allergic reactions, asthma attacks, or cardiac events.² An in-depth understanding of potential medical emergencies, along with a swift, effective response, is essential for ensuring patient safety and wellbeing. Prosthodontic professionals must be equipped to recognize the symptoms of these

emergencies and initiate appropriate interventions to stabilize patients immediately.

To enhance preparedness, it is crucial to establish a well-defined emergency response protocol, provide staff training, and maintain a well-stocked emergency kit.³ Additionally, obtaining a detailed medical history for each patient can help identify and mitigate risks, tailoring care to minimize the likelihood of complications.⁴

Medical emergencies in prosthodontic offices demand immediate, skilled management, highlighting the need for dental professionals to be well-versed in emergency protocols, trained in response techniques, and equipped with necessary supplies.⁵ This overview seeks to describe the types of medical emergencies that may arise in a prosthodontic context, offering guidance for effective management to uphold patient safety.

Angina and Myocardial Infarction (MI)



Fig. 1: Patient in a semi-upright position, administer soluble Aspirin (300 mg) (*Source: provided by author*)

Angina, a temporary chest pain due to reduced oxygen supply to the heart muscle, can occur in dental settings, often triggered by stress, anxiety, exertion, heavy meals, or extreme temperatures. Symptoms include chest pain or tightness, discomfort radiating to the neck, throat, arms, stomach, or back, along with lightheadedness, nausea, shortness of breath, and sweating. Management involves pausing the dental procedure, reassuring the patient, removing any items from the mouth, and positioning the patient comfortably.

Administer Glyceryl trinitrate (GTN) spray or tablets under the tongue, and provide oxygen as needed. Monitor the pulse, as simple angina usually subsides with rest and GTN. Persistent pain or an irregular pulse may indicate myocardial infarction

(MI), especially if symptoms worsen despite GTN.^{6,7}

Myocardial infarction (MI), a more severe condition, results from sudden or progressive loss of blood flow to the heart muscle, potentially leading to cardiac arrest. Symptoms resemble angina but are more intense and prolonged, with central chest pain that radiates to the neck, jaw, arms, back, or stomach, accompanied by sweating, shortness of breath, nausea, dizziness, and weakness.

Persistent or worsening pain, along with an irregular pulse, suggests MI, requiring immediate emergency transfer to a hospital. Position the patient in a **semi-upright position**, administer soluble **Aspirin (300 mg)** for chewing and swallowing, and give at least two doses of sublingual GTN.

Establish IV access, and consider giving Metoclopramide (10 mg for adults over 60 kg or 5 mg for smaller adults) and analgesics like Paracetamol (1000 mg IV for adults over 50 kg, or 750 mg IV for

lighter adults). Oxygen should only be provided if the patient is hypoxic. If consciousness declines or signs of cardiac arrest appear, initiate CPR until emergency help arrives.⁸

Cardiac Arrest

CPR revised guidelines: Think C-A-B

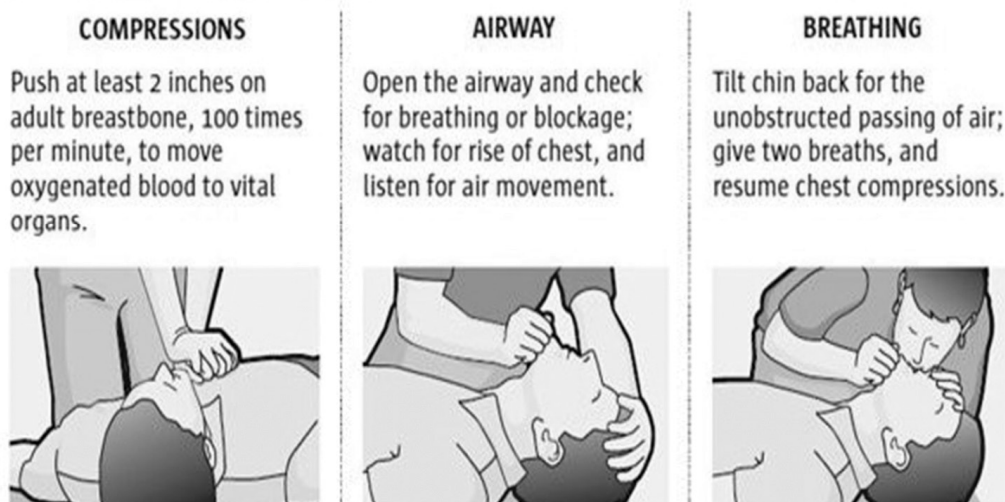


Fig. 2: Cardiopulmonary Resuscitation (CPR)

Cardiac arrest is a sudden cessation of heart function that can result in hypoxic damage to vital organs, particularly the brain, due to inadequate oxygen supply. This life-threatening condition causes the individual to lose consciousness and stop normal breathing, often occurring abruptly and without warning. Neurons begin to die within 4-6 minutes without oxygen, making immediate response critical; prompt defibrillation (if indicated) and high-quality **Cardiopulmonary Resuscitation (CPR)** significantly improve the chances of survival.⁹ The availability of **Automated External Defibrillators (AEDs)** has increased, as they can assess heart rhythm, guide CPR with voice commands, and provide instructions for shock delivery. In environments lacking AEDs, CPR must continue until professional assistance arrives, which can be delayed in busy settings, emphasizing the need for dental practices to invest in AEDs.

To identify cardiac arrest, look for signs such as unresponsiveness, unconsciousness, and the absence of normal breathing or gasping. Severe cerebral hypoxia may also lead to seizures.¹⁰ Management begins with calling for help and requesting a defibrillator and emergency drug kit while initiating CPR immediately. Begin with chest

compressions, and if possible, have a second person prepare to provide ventilations using a bag valve mask. Perform CPR in a ratio of 30 compressions to 2 ventilations until advanced help or an AED arrives. If using an AED, continue CPR while attaching the pads, pausing only when the AED analyzes the rhythm. Follow the AED's instructions for delivering shocks ensuring no one touches the patient during this process and resume CPR in a **30:2** ratio after delivering the shock.

Once the patient shows signs of life, place them in the recovery position, ensuring oxygen saturation remains above 94% and providing supplemental oxygen as needed. Continuous post-resuscitation care is essential, as the risk of a second cardiac arrest remains high. Improving patient outcomes relies on early recognition of cardiac arrest, quick calls for help, immediate CPR to deliver oxygen to starving cells, timely defibrillation for shockable rhythms, and transferring patients to a cardiac care facility for further evaluation and treatment.^{11,12}

- Top of Form
- Bottom of Form
- Top of Form
- Bottom of Form

Acute Asthma Attacks



Fig. 3: Management of acute asthma attack (Source: provided by author)

An acute asthma attack occurs when the airways become severely narrowed and inflamed, leading to difficulty breathing, wheezing, and coughing. It can be triggered by allergens, respiratory infections, or environmental factors, requiring immediate medical attention to restore airflow. Acute asthma attacks in prosthodontic settings can be triggered by factors such as stress, anxiety, or respiratory infections, which are not uncommon during dental procedures. Symptoms of an asthma attack include difficulty breathing, coughing, wheezing, chest tightness, rapid breathing, use of accessory muscles for respiration, tachycardia, and a pale, anxious appearance. For immediate management, keep the patient seated and administer two puffs of **Salbutamol (100 µg per puff)** via an inhaler.¹³

If the response is inadequate, additional puffs through a spacer device may be given, and oxygen supplementation should be considered. If the patient's condition does not improve, immediate transfer to a medical facility is essential, as severe attacks may not respond to standard bronchodilator therapy and can be life-threatening without advanced care.¹⁴ Signs of a critical, life-threatening asthma episode include a silent chest, poor respiratory effort, cyanosis, SpO₂ below 92%, fatigue, confusion, and a weak or irregular pulse. In such cases, prompt hospital transfer is crucial, alongside oxygen supplementation.

Emergency treatment includes administering Salbutamol (100 µg per puff) with up to four puffs through a spacer device, repeating every 2 minutes as needed, up to a maximum of ten puffs. If available, Salbutamol 5 mg may also be delivered via nebulizer. Additionally, Hydrocortisone 100 mg IV or Prednisolone 40–50 mg orally should be administered to adults.^{15,16}

HYPOGLYCEMIA

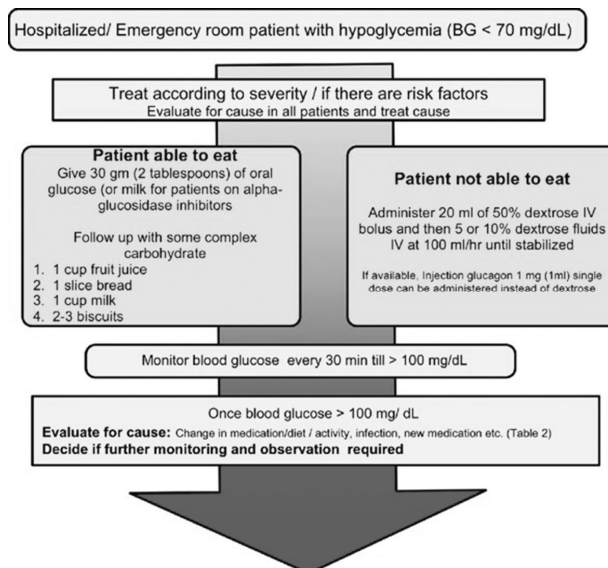


Fig. 4: Management of hypoglycemia

Hypoglycemia is a condition characterized by abnormally low blood sugar levels, which can lead to symptoms such as shakiness, sweating, confusion, dizziness, and even loss of consciousness if not treated. It is commonly caused by excessive insulin, inadequate food intake, or increased physical activity, and can be managed by consuming fast-acting carbohydrates. Hypoglycemia, marked by dangerously low blood glucose levels, can severely impair brain function and potentially cause permanent neurological damage if not treated swiftly. This condition frequently affects individuals with diabetes who rely on insulin,

those who miss meals, and is a common cause of unconsciousness in children.

Symptoms typically manifest when blood glucose levels fall below 70 mg/dL and can include signs such as anxious or aggressive behavior, sweating, nausea, increased hunger, visual disturbances, convulsions, and loss of consciousness.¹⁷ Management of hypoglycemia varies depending on the patient's level of consciousness. For conscious individuals, administering 10-20 grams of glucose can be effective in quickly raising blood sugar levels. This can be accomplished with 10 grams of granulated sugar or **15 grams of glucose** from two teaspoons of Glucon-D powder, with the option for repeat doses every 10-15 minutes if symptoms persist. Following this initial treatment, providing a carbohydrate-rich snack or meal is essential for stabilizing glucose levels. In cases where the patient is unconscious, it is crucial first to ensure the airway is clear and position them in the recovery position.¹⁸

Administer **oxygen at a rate of 15 L/min** and prepare to inject Glucagon intramuscularly into the anterolateral thigh. If Glucagon is not available, emergency transfer should be arranged, and 100 mL of 10% dextrose should be administered intravenously. For severe hypoglycemia, a larger dose of 50 mL of 50% dextrose may be necessary; it is important to note that higher concentrations of dextrose are thicker and require the use of a larger bore cannula for administration. Once the patient regains consciousness, follow up with oral glucose and a carbohydrate-rich meal to prevent recurrence of hypoglycemia.^{19,20}

Addisonian Crisis



Fig. 5: Management of Addisonian crisis

An Addisonian crisis, or acute adrenal insufficiency, occurs when a patient experiences a sudden drop in blood pressure due to an insufficient cortisol response to stress, which can be either physiological or psychological. This life-threatening condition is more likely in individuals with Addison's disease, those with hypopituitarism, or patients on long-term glucocorticoid therapy who cannot produce adequate cortisol during stress.

Symptoms include marked hypotension, manifesting as weakness, confusion, dizziness, drowsiness, or even loss of consciousness, as well as nausea, vomiting, and, in some cases, seizures.²¹ In managing an Addisonian crisis, it is critical to lay the patient flat, administer **high-flow oxygen**, and arrange for an urgent transfer to a medical facility. Immediate steps include establishing IV access and administering **Hydrocortisone sodium succinate**: children aged 2 to 11 years should receive 2-4 mg/kg body weight, while those over 11 years should be given 100 mg intravenously or intramuscularly if IV access is unavailable.

Additionally, initiate an IV infusion of 0.9% Normal Saline to support blood pressure and prevent dehydration until the patient can receive comprehensive medical care.²²

Airway Obstruction



Fig. 6: Heimlich maneuver

Airway obstruction occurs when the normal flow of air is blocked or restricted, leading to difficulty breathing. This can be caused by factors such as choking, swelling, foreign objects, or conditions like asthma or anaphylaxis, and requires prompt medical intervention to restore airflow. In prosthodontics, acute airway obstruction though rare requires prompt and effective management, particularly since the mouth is the primary area of focus. Prevention is essential, but when airway obstruction does occur, recognizing the signs is critical. These may include signs of patient distress, unusual noises like gurgling, crowing, or snoring, strained inspiratory efforts, and, in cases of complete obstruction, silence, indicating total blockage and potential cyanosis or loss of consciousness.

Immediate management begins with encouraging the patient to cough to clear any obstruction. If a solid object is visible, carefully remove it with appropriate instruments, while fluid obstructions should be addressed using high volume suction. If obstruction persists, administer back blows up

to five sharp slaps between the scapulae while the patient leans forward followed by up to five abdominal thrusts (**Heimlich maneuver**) from behind the patient.²³ If these methods do not clear the airway, alternate between back blows and abdominal thrusts.

If the patient loses consciousness, lay them flat and begin **CPR**, prioritizing chest compressions even if a pulse is present, as these may help expel the obstruction. For unresolved partial obstructions, transfer the patient urgently and provide oxygen supplementation. In cases of complete obstruction that cannot be managed with standard methods and without access to laryngoscopy, emergency procedures like **jet insufflation or cricothyroidotomy** may be required. Jet insufflation involves inserting a large-bore cannula (12–14 gauge) through the cricothyroid membrane and connecting it to high-flow oxygen, enabling temporary ventilation until further medical intervention is available.^{24,25}

Anaphylaxis



Fig 7: Management of Anaphylaxis

Anaphylaxis is a severe, rapid allergic reaction that can lead to life-threatening symptoms like difficulty breathing, swelling, and a drop in blood pressure. It is commonly triggered by allergens such as foods, insect stings, medications, or latex. Anaphylaxis is classified into four types based on the immune mechanism: Type I (IgE-mediated), the most common, is triggered by allergens like food or stings; Type II (cytotoxic), which involves antibodies targeting specific cells; Type III (immune complex-mediated), which results from immune complexes causing inflammation; and Type IV (delayed-type hypersensitivity), a T-cell mediated response often associated with conditions like contact dermatitis.

Anaphylaxis is a rapid, severe, and potentially fatal allergic reaction that may occur upon exposure to allergens such as topical anesthetic gels, chlorhexidine mouthwash, or latex gloves in susceptible individuals. Prompt recognition and action are essential to manage this life-threatening condition effectively. Signs include a flushed, warm face, widespread itchy rash, breathing difficulties (such as stridor, wheezing, or hoarseness), and a pulse that may initially be fast but can weaken or become undetectable, potentially leading to hypotension and cardiac arrest. Management begins by ensuring the patient's airway remains open, followed by administering adrenaline.²⁶ Position the patient in a **supine position** unless they prefer sitting due to breathing difficulties, and prepare for an emergency transfer to a medical facility.

While waiting, administer oxygen at 15 L/min, continuously monitor and support the airway, and provide **Chlorpheniramine maleate and Hydrocortisone sodium succinate** intramuscularly or intravenously. Establish IV access to deliver **Ringer's lactate** or 0.9% Normal saline for circulatory support, and reassess for additional adrenaline if needed. Should cardiac arrest occur, initiate CPR immediately to support the patient until further medical help arrives.²⁷

Grand Mal seizures



Fig. 8: 1st Aid for Seizure

Seizures are sudden, uncontrolled electrical disturbances in the brain that can cause a variety of symptoms, including convulsions, loss of consciousness, muscle stiffening, or unusual sensations. They can be triggered by various factors, such as epilepsy, head injury, fever, low blood sugar, or infections. Seizures are classified into two main types: **focal seizures**, which affect a specific area of the brain, and **generalized seizures**, which affect both sides of the brain. Prompt medical intervention is necessary to manage and treat seizures, especially if they last longer than five minutes or if multiple seizures occur in a row. Tonic-clonic seizures, commonly known as Grand Mal seizures, are characterized by their dramatic manifestations and can occur in individuals with epilepsy or other seizure disorders. Prior to dental procedures, it is essential to assess a patient's seizure history and adherence to medication, as those experiencing frequent seizures or irregular use of medication are at an elevated risk.

Treatments should be conducted in a calm, stress-free environment, while also minimizing potential seizure triggers. During a Grand Mal seizure, the patient may initially experience an aura, marked by changes in behavior and a sense of detachment. This phase is followed by a tonic phase, where the body becomes rigid, accompanied by loss of consciousness and balance, and sometimes a vocalization. The subsequent clonic phase involves rhythmic jerking movements that can last up to two minutes, with possible mouth rigidity and frothy saliva.

There may also be cyanosis around the mouth due to impaired breathing, and urination can occur. Effective management of a Grand Mal seizure focuses on injury prevention.²⁸ Clear the area of sharp objects and create a safe space by using cushions or blankets, especially for the patient's head. It is crucial not to restrain the patient or insert any objects between their teeth. Administer supplemental oxygen at a rate of 15 L/min and have suction equipment ready to clear fluids from the oral cavity after the seizure has concluded. Check blood glucose levels to rule out hypoglycemia, particularly if the patient has no previous history of seizures.

Post-seizure, offer reassurance and empathy to the patient, explaining what occurred while examining them for any injuries or bleeding. Position the patient in the recovery position, provide oxygen if necessary, and remain with them

until they are fully recovered. Avoid giving any oral substances until the patient is completely conscious to prevent aspiration, and do not attempt to wake a patient who is still sleeping after the seizure.

If the seizure lasts longer than 5 minutes or if there is repeated seizure activity without full recovery, this may indicate status epilepticus, which is a medical emergency requiring immediate attention. Arrange for urgent transfer to a medical facility and, if possible, administer intravenous midazolam. If intravenous access is not achievable, alternative routes such as rectal midazolam, buccal midazolam gel, or nasal midazolam spray can be considered, keeping in mind that availability may vary. Always refer to updated guidelines to determine the most appropriate formulations for treatment.^{29,30}

Syncope

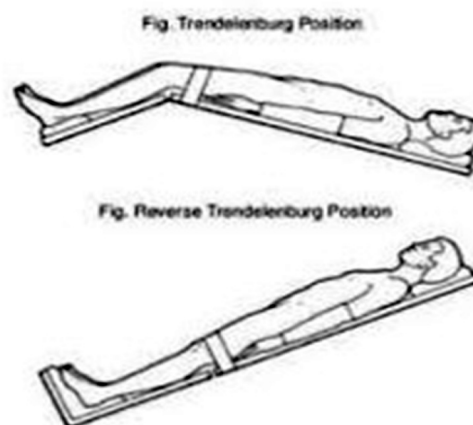


Fig. 9: 1st Aid for Syncope

Syncope, or fainting, occurs when there is an insufficient supply of glucose and oxygen to the brain, resulting in a sudden loss of consciousness and collapse. This condition often arises from decreased effective brain perfusion.³¹ Common symptoms preceding syncope include feelings of illness, nausea, lightheadedness, blurred vision, pallor, and sweating, particularly on the forehead. The patient may abruptly lose consciousness and fall, with the potential for seizures if they are not quickly laid flat.

In a dental setting, effective management of syncope involves several steps. First, ensure the patient's airway is clear and provide reassurance. Position the patient flat on their back, or elevate their legs to enhance blood flow to the brain. Ensure adequate ventilation by opening a window or using a fan, while avoiding overcrowding around the patient. **Trendelenburg position** involves

placing the patient in a supine position with the head lower than the feet, typically at a 15-30 degree angle. This position is often used in cases of shock or to increase venous return to the heart, as it helps improve blood circulation to vital organs. **Reverse Trendelenburg position** is the opposite, where the patient is positioned with the head elevated higher than the feet, also at a 15-30 degree angle.

This position is commonly used during surgeries involving the abdomen or pelvis, as it helps reduce pressure on the diaphragm and improves visibility in those areas. It can also aid in managing conditions like increased intracranial pressure. Applying a cold towel to the forehead can help. Supplemental oxygen may be administered, though recovery from a simple fainting episode is typically rapid. Once the patient regains consciousness, encourage them to consume a sugary drink to help stabilize their blood sugar levels, and check for any injuries that may have occurred during the fall. By promptly addressing syncope and providing appropriate care, dental professionals can help ensure patient safety and comfort.³²

Prosthodontic Emergencies



Fig. 10: Teledentistry

In the geriatric population, prosthodontic emergencies require careful management due to potential comorbidities and limited access to in-office dental care, especially in times of restricted healthcare access like the COVID-19 pandemic.

For patients with removable partial dentures, emergencies such as breakage or poor fit can be addressed by triaging through teledentistry, with the recommendation to suspend use to prevent further issues. In cases of complete denture fractures where the segments still fit reasonably well, triaging and teledentistry can guide patients until lab-based repairs are possible, following strict biosafety guidelines. For cantilever bridges or resin-bonded fixed partial dentures that become dislodged, patients often report the prosthesis simply falling out; hypersensitivity in exposed abutments can be managed with **teledentistry**, and application of silver diamine fluoride (SDF) to exposed vital abutment teeth may provide temporary relief until a full treatment is feasible.

Conventional fixed prostheses may also experience fractures; if asymptomatic, they can be monitored until post-pandemic, but in cases where fractured parts impinge on tissue, the American Dental Association's interim guidelines suggest cautious removal of the bridge with a crown remover. Single or multiple implant-supported fixed prostheses may encounter biological emergencies, including acute peri-implantitis, symptomatic or asymptomatic implant failure. Initial management involves draining pus and debridement under local anesthesia, with further therapeutic care following the **AAA protocol** (advice, antibiotic, analgesic).

Mechanical issues like screw loosening can often be temporarily managed by retightening with the appropriate screwdriver, while fractured screws are complex and ideally postponed. Implant-supported removable prostheses in geriatric patients may also present biological and mechanical challenges; gingival hyperplasia beneath bars can be temporarily managed with topical astringents combined with anesthetic, with instructions to suspend denture use. Loosened attachments can similarly be retightened with the correct torque screwdriver, while fractured acrylic dentures may benefit from temporary repair resins until a replacement can be fabricated.^{33,34}

Emergency	Symptoms	Immediate Management	Further Actions
Syncope	Lightheadedness, nausea, pallor, sweating	Position flat or raise legs, ensure ventilation, give oxygen if needed	Once conscious, offer a sugary drink; check for injuries
Hypoglycemia	Anxious/aggressive behavior, sweating, dizziness, low blood glucose	Give glucose (sugar or Glucon-D) if conscious, position in recovery position if unconscious, give oxygen if needed	If severe, administer IV dextrose or Glucagon and transfer if unconscious

table cont.....

Emergency	Symptoms	Immediate Management	Further Actions
Airway Obstruction	Strained breathing, cyanosis, unresponsive if complete obstruction	Encourage coughing, remove object if visible, perform back blows/ abdominal thrusts	If unconscious, initiate CPR, transfer if unresolved
Anaphylaxis	Rash, difficulty breathing, low blood pressure	Supine position, administer adrenaline, oxygen, and antihistamines	Establish IV, administer fluids, transfer to hospital; continue monitoring for cardiac symptoms
Angina	Chest pain, discomfort in neck/arms, nausea, sweating	Stop procedure, reassure patient, remove objects from mouth, administer GTN and oxygen	If persistent pain or irregular pulse, suspect MI and follow MI protocol
Myocardial Infarction (MI)	Severe chest pain, radiating to jaw/arms, sweating, nausea	Semi-upright position, give 300 mg Aspirin to chew, two doses GTN, oxygen if hypoxic	Establish IV, administer pain relief, transfer to hospital
Cardiac Arrest	Unconsciousness, no normal breathing	Call for help, begin CPR, use AED if available	Continue CPR and AED use until emergency help arrives; transfer for post-resuscitation care
Acute Asthma Attack	Difficulty breathing, wheezing, rapid breathing, chest tightness	Seat patient, administer Salbutamol (inhaler) and oxygen	If no response, repeat Salbutamol with spacer; consider IV/transfer to hospital
Addisonian Crisis	Weakness, confusion, low blood pressure, nausea	Lay flat, administer oxygen, IV fluids, give Hydrocortisone	Arrange urgent transfer to hospital
Grand Mal Seizure	Rigidity, jerking movements, cyanosis	Clear area, cushion head, do not restrain, provide oxygen	Check blood glucose, position in recovery after seizure, monitor until fully alert; transfer if seizure >5 minutes
Prosthodontic Emergencies	Fractured dentures or dislodged prostheses	Teledentistry for triage, instruct to avoid use if needed	Guide for repairs in dental lab or follow-up; manage symptoms with temporary measures like SDF or analgesics

Emergency Equipments and Drugs in Prosthodontics



Fig. 11: Emergency Equipment and Drugs Kit

In the field of prosthodontics, having the right resuscitative equipment and core emergency medications is crucial for ensuring patient safety during procedures that may pose risks of medical emergencies. Essential equipment includes reliable oxygen sources, stethoscopes for auscultation, respiratory support tools, and devices for intravenous (IV) and intraosseous access, enabling prompt intervention when necessary.

Among the core emergency drugs, oxygen is vital for managing hypoxemia and can be delivered through various means, such as bag-valve masks, to support patients in distress.³⁵ Nitroglycerin is particularly important for patients experiencing acute chest pain, as it effectively relaxes vascular smooth muscle in the coronary arteries, alleviating discomfort. Aspirin plays a critical role in cases of suspected myocardial infarction by inhibiting platelet aggregation and reducing the risk of clot formation. In scenarios of anaphylaxis, epinephrine (1:1000) is indispensable; it stimulates alpha- and beta-adrenergic receptors to counteract severe allergic reactions.³⁶ For patients suffering from bronchospasms, albuterol serves as an effective bronchodilator, while aromatic ammonia can be used as a respiratory stimulant in instances of syncope. Managing allergic reactions necessitates the use of diphenhydramine, an antihistamine that alleviates symptoms. In the event of hypoglycemia, administering 50% dextrose can quickly restore blood sugar levels, whether orally or via IV/IM in unconscious patients.³⁷ Additionally, vasopressors like ephedrine and phenylephrine may be utilized to address hypotension; ephedrine is particularly effective for bradycardia, while phenylephrine assists in cases of tachycardia.

Corticosteroids such as dexamethasone and hydrocortisone are essential for treating severe allergies and acute adrenal insufficiency, respectively.³⁸ Muscle relaxants, including succinylcholine, dantrolene (for malignant hyperthermia), and sugammadex (for reversing neuromuscular blockade), play a role in managing complications related to anesthesia. In terms of seizure management, anticonvulsants like diazepam, lorazepam, and midazolam act on the GABA system to provide rapid control.

Reversal agents, such as naloxone for opioid overdose and flumazenil for benzodiazepine overdose, are critical in emergencies involving these substances.³⁹ Anticholinergics like atropine are effective in treating bradycardia by blocking

vagal stimulation, while antihypertensives such as esmolol, labetalol, and hydralazine help manage hypertension during stressful surgical procedures. Finally, antiarrhythmics like amiodarone and adenosine can be lifesaving for patients experiencing ventricular arrhythmias or paroxysmal supraventricular tachycardia. Diuretics such as furosemide (Lasix) are used to address fluid buildup, which can complicate clinical presentations. By ensuring availability and familiarity with this essential equipment and medications, prosthodontic practitioners can enhance their preparedness for any medical emergencies that may arise, ensuring better outcomes and patient safety.⁴⁰

Importance of Training and Preparedness

The significance of training and preparedness in managing medical emergencies within prosthodontics cannot be overstated. Comprehensive training programs that incorporate role-play simulations have proven to be highly effective in enhancing dental students' knowledge and skills in handling medical emergencies. Research shows that students demonstrate a significant improvement in their test scores following such training, highlighting the value of hands-on learning experiences.

In prosthodontic settings, where procedures can often be lengthy and may provoke patient anxiety, having established emergency protocols is vital. Dental offices should implement structured emergency response plans, including basic life support (BLS) training for all staff members, and conduct regular drills to ensure everyone is familiar with their roles during a crisis. Furthermore, maintaining a well-stocked emergency drug kit and a reliable oxygen supply is essential; for instance, administering aspirin can be critical for patients suspected of experiencing a myocardial infarction.

Additionally, the use of vital signs monitoring equipment is indispensable, as a substantial percentage of dental practitioners recognize its importance in assessing a patient's condition before treatment. By fostering an environment of preparedness through rigorous training, established protocols, and adequate equipment, prosthodontists can ensure a swift and effective response to any medical emergencies that may arise, ultimately safeguarding patient health and enhancing the overall quality of care.^{41,42}

CONCLUSION

While emergency preparedness is widely recognized as crucial, many dental practitioners lack sufficient training and confidence in handling medical emergencies. Research has shown that a significant number of dentists have not undergone formal training in emergency management, underscoring the need for continuous education and skill development in dental practices.

Conversely, some believe that the relatively low incidence of emergencies in dental settings may contribute to a sense of complacency among practitioners. However, the potentially serious outcomes of being unprepared highlight the importance of maintaining vigilance and consistently enhancing emergency response protocols.

REFERENCES

1. Srivatsa G. Urgencies in prosthodontics- "Be precise and make a difference". J Indian Prosthodont Soc. 2018;18(Suppl 2). doi: 10.4103/0972-4052.246711.
2. Amrish B, Sonam M. Medical Emergencies in Dental Clinic. 2023. doi: 10.2174/9789815136470123010005.
3. Al-Sebaei MO. Evaluating the use of role-play simulations in teaching management of medical emergencies in the dental clinic. BMC Med Educ. 2023. doi: 10.1186/s12909-023-04818-9.
4. Preparing the Dental Office for Medical Emergencies. 2023. doi: 10.1002/9781119362579.ch3.
5. Lindsay P, Brady N, Overby M, Zhu J, Ferraro NF. Emergency protocol in the dental clinic: Assessing medical emergency training requirements and guidelines for dentists. J Am Dent Assoc. 2023. doi: 10.1016/j.adaj.2022.12.004.
6. Fernandes A, Malik J, Ansari S, Murali S, Thirupathii J. Knowledge, attitude, and practice of dentists in the management of medical emergencies in India: A cross-sectional study. J Oral Biol Craniofac Res. 2023. doi: 10.1016/j.jobcr.2023.10.007.
7. Sharma A, Sharma N, Gupta R, Sharma I, Sahi S, Sharma S. A brief review on medical emergencies in dental practice. Int J Appl Dent Sci. 2020. doi: 10.22271/ORAL.2020.V6.I3J.1025.
8. Manton JW, Kennedy KS, Lipps J, Pfeil S, Cornelius BW. Medical Emergency Management in the Dental Office (MEMDO): A Pilot Study Assessing a Simulation-Based Training Curriculum for Dentists. Anesth Prog. 2021. doi: 10.2344/ANPR-67-04-04.
9. Uppal N. Medical emergencies: Quick-release mechanism. Br Dent J. 2017. doi: 10.1038/SJ.BDJ.2017.691.
10. Umek N, Šoštarič M. Medical emergencies in dental offices in Slovenia and readiness of dentists to handle them. Signa Vitae. 2018. doi: 10.22514/SV141.032018.7.
11. Touyz LGZ. Walk-in Emergencies in Dentistry. 2023. doi: 10.59657/2993-0863.brs.23.007.
12. Khamashta L, Ledezma L. Medical emergencies in the dental office. Eur J Orthod. 2015. doi: 10.1093/EJO/CJV020.
13. Shah R, Venkatesh C, Patel P, Makadia N. Medical emergencies in dental clinic. J Res Med Dent Sci. 2016. doi: 10.24896/JRMDS.V4I1.166.
14. Malamed SF. Medical emergencies in the dental surgery. Part 1: Preparation of the office and basic management. J Ir Dent Assoc. 2015.
15. Laurent F, Augustin P, Youngquist ST, Segal N. Medical emergencies in dental practice. 2014. doi: 10.1051/MBCB/2013104.
16. Bijle DM. Medical emergencies in dental office. J Int Oral Health. 2013.
17. Gehlen EP, Cunha LC. Emergências médicas na prática odontológica. 2015. doi: 10.18256/2238-510X/J. Oral Investigations. V3N1P28-32.
18. Jevon P. Medical emergencies in the dental practice poster: revised and updated. Br Dent J. 2020. doi: 10.1038/S41415-020-1789-Y.
19. Kumar K, Mukhi CS, Post-graduate, Student. Basic Resuscitation in Dental Office: A Review. 2014.
20. Aldhuwayhi S, Shaikh SA, Thakare AA, Mustafa MZ, Mallineni SK. Remote Management of Prosthodontic Emergencies in the Geriatric Population During the Pandemic Outbreak of COVID-19. Front Med (Lausanne). 2021;8:648675. doi: 10.3389/fmed.2021.648675.
21. Tariq K, Wajahat M, Hassan M, Arif A. Experience and Preparedness of Medical Emergency among Dentists of Private Dental Teaching Hospitals of Lahore. Eur J Gen Dent. 2022. doi: 10.1055/s-0042-1742644.
22. Mohideen K, Thayumanavan B, Balaji S, Balasubramaniam M, Vidya KM, Rajkumari S. Management of Medical Emergencies in Dental Office - A Review. Int J Med Health Sci. 2017.
23. Fergeson JE, Patel SS, Lockey RF. Acute asthma, prognosis, and treatment. J Allergy Clin Immunol. 2017;139(2):438-47.
24. Marsh B, Drake MG. Outpatient management of acute exacerbations of obstructive lung diseases. Med Clin North Am. 2017;101(3):537-51.
25. Hahner S. Acute adrenal crisis and mortality in adrenal insufficiency. Ann Endocrinol.

- 2018;79(3):164-6.
26. Paur THK, Stikkelbroeck NMML, *et al.* Adrenal crisis: still a deadly event in the 21st century. *Am J Med.* 2016;129(3):339.
 27. Schwartz A. Airway management for the oral surgery patient. *Oral Maxillofac Surg Clin North Am.* 2018;30(2):207-26.
 28. Chapman J, Lalkhen AG. Anaphylaxis. *Anaesth Intensive Care Med.* 2017;18(1):16-21.
 29. Young NH, Nimmo GR. Anaphylaxis. *Medicine.* 2017;45(3):157-62.
 30. Moore LE, Kemp AM, Kemp SF. Recognition, treatment, and prevention of anaphylaxis. *Immunol Allergy Clin North Am.* 2015;35(2):363-74.
 31. Waller JR, Waller DG. Drugs for systemic hypertension and angina. *Medicine.* 2018;46(9):566-72.
 32. Dym H, Barzani G, *et al.* Emergency drugs for the dental office. *Dent Clin North Am.* 2016;60(2):287-94.
 33. Herman WW, Ferguson HW. Dental care for patients with heart failure: an update. *J Am Dent Assoc.* 2010;141(7):845-53.
 34. Yates EJ, Schmidbauer S, *et al.* Out of hospital cardiac arrest termination of resuscitation with ongoing CPR: an observational study. *Resuscitation.* 2018;130:21-7.
 35. Fernando SM, Vaillancourt C, *et al.* Analysis of bystander CPR quality out of hospital cardiac arrest using data derived from AED. *Resuscitation.* 2018;18:138-43.
 36. Pollack RA, Brown SP, *et al.* Bystander automated external defibrillator application in non-shockable out-of-hospital cardiac arrest. *Resuscitation.* 2019;137:168-74.
 37. Bansal N, Dhaliwal R, *et al.* Management of diabetes in elderly. *Med Clin North Am.* 2015;99(2):351-77.
 38. Johnson EI. Seizures & epilepsy. *Med Clin North Am.* 2019;103(2):309-24.
 39. Thijs RD, Surges R, *et al.* Epilepsy in adults. *Lancet.* 2019;393(10172):689-701.
 40. Paris M, Reddy U. Update on the management of status epilepticus. *Anaesth Intensive Care Med.* 2018;19(3):83-6.
 41. Papavasiliou AS, Kotsalis C, *et al.* Intravenous midazolam in convulsive status epilepticus in children with pharmacoresistant epilepsy. *Epilepsy Behav.* 2009;14(4):661-4.
 42. Numeroso F, Mossini G, *et al.* Emergency department management of patients with syncope according to the 2018 ESC guidelines. *Int J Cardiol.* 2019;283:119-21.
-