

Role of Cyclic Negative Pressure wound Therapy on Skin Graft Donor Site

Jackson Nuli¹, Ravi Kumar Chittoria², Neljo Thomas³

How to cite this article:

Jackson Nuli, Ravi Kumar Chittoria, Neljo Thomas/ Role of Cyclic Negative Pressure wound Therapy on Skin Graft Donor Site/RFP Journal of Dermatology 2022;7(2):57-59.

ABSTRACT

Cyclic application of “negative pressure” results in a superior local enhancement of cutaneous microcirculation with regards to blood flow and consecutive tissue oxygenation. Beyond that, repeated alterations between different levels of “negative pressure” due to cyclic application represent a greater stimulus for remote conditioning effects, indicating a superior local interaction with the underlying tissue. Here we showed the beneficial effect of cyclic Negative Pressure wound Therapy (NPWT) on donor site after skin graft.

Keywords: Skin Graft Donor Site; Cyclic Negative Pressure Wound Therapy.

INTRODUCTION

Since the introduction of the cyclic negative pressure wound therapy (NPWT) system by Morykwas and Argenta, it has been applied to a number of wounds and has become an influential and effective technique for healing simple and complex wounds. The conventional cyclic NPWT system adopts either ‘intermittent’ or ‘continuous’ mode.

While the continuous mode constantly applies a sub-atmospheric pressure of -125 mmHg, the intermittent mode creates a sub-atmospheric pressure of -125 mmHg for 5 minutes and a 2-minute resting phase of 0 mmHg.

In experiments performed on animal models, the intermittent mode showed increased perfusion level and formation of granulation tissue in the wound area compared with the continuous mode.^{1,2} Despite the effectiveness of intermittent mode in wound healing, it has been avoided in clinical application because of the pain occurring every few minutes during the initiation phase of the system to reach -125 mmHg.³⁻⁶

The cyclic NPWT system is similar to the intermittent mode in terms of using the same maximal sub atmospheric pressure, but the pressure never reaches zero in the cyclic mode. So, it continuously creates certain pressure gradient that oscillates between -125 mmHg and the preset sub atmospheric pressure. The cycle runs based on the changes in sub atmospheric pressure, not time, and thus its frequency reflects the wound volume. In this article we present a case of a 54 years old male who presented with a chronic non healing ulcer on his back and the use of cyclic NPWT.

MATERIAL AND METHODS

This study was conducted in the department of plastic surgery in a tertiary care institute. Informed

Author Affiliation: ¹International Visitor, Department of Plastic Surgery, ²Professor & Head of IT Wing and Telemedicine, Department of Plastic Surgery & Telemedicine, ³Senior Resident, Department of Plastic Surgery, Jawaharlal Institute of Postgraduate Medical Education and Research, Pondicherry 605006, India.

Corresponding Author: Ravi Kumar Chittoria, Professor & Head of IT Wing and Telemedicine, Jawaharlal Institute of Postgraduate Medical Education and Research, Pondicherry 605006, India.

Email: drchittoria@yahoo.com

Received on: 13.08.2022

Accepted on: 15.09.2022

consent was obtained from the patient under study. Department scientific committee approval was obtained. It is a single center, non-randomized, non-controlled study. The patient under study was a 54 years old, with no other known comorbidities. Patient was analyzed systematically and was found to have an 8cm by 6 cm non healing ulcer on the right side of his back close to the midline. Wound bed was prepared in accordance with Timers 11 concept mentioned in the guidelines, the ulcer was serially assessed and documented according to

Bates – Jensen wound assessment tool. Non-viable necrotic tissue was managed with multiple sessions of surgical & hydro debridement. Infection was managed with local antimicrobials & antibiotics according to culture sensitivity. Eventually a split thickness skin graft was harvested from the posterior aspect of his upper left thigh for wound coverage. The donor site measured approximately 12 cm by 10 cm.) After application of collagen. (Fig. 1) Cyclic NPWT was commenced on the donor site. (Fig. 2)



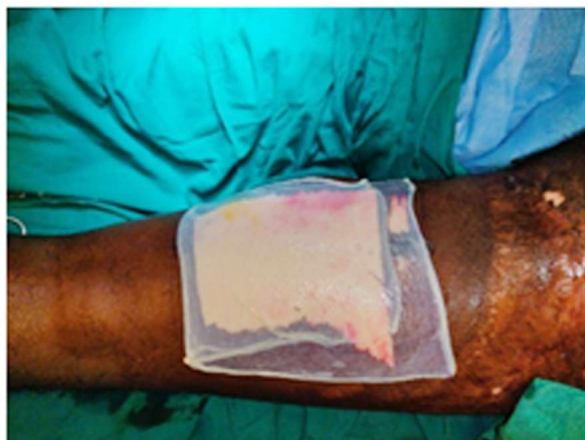

Fig. 1: Collagen application on donor site.



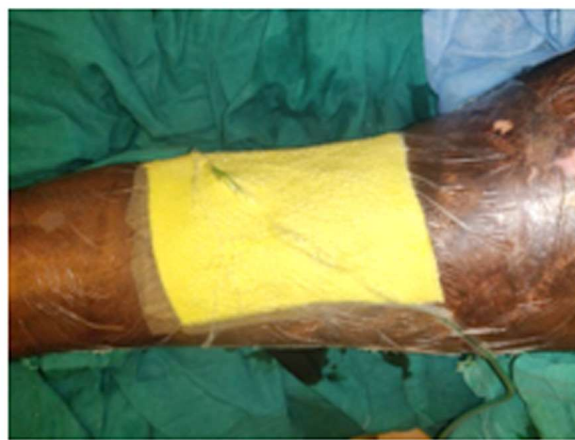

Fig. 2: Donor site on cyclic NPWT

RESULTS

Donor graft site improved well on cyclic NPWT. (Fig. 2).



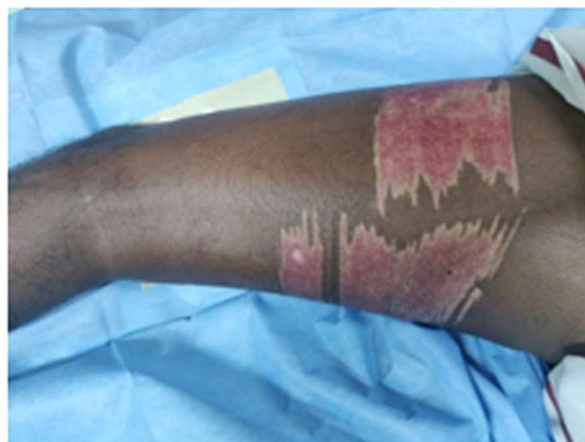

Fig. 2: Donor site healed on cyclic NPWT

DISCUSSION

The cyclic mode operates its negative pressure in a manner similar to the sine wave by cycling through the designated negative pressures. Once it hits the upper target pressure of -125 mmHg, the pressure system shuts off and the pressure slowly drops till

the lower target pressure is reached, regardless of time. As the change in the intralesional pressure is measured, the drop velocity of the pressure is closely associated with the defect volume in the cyclic mode. In other words, the larger the volume of defect, the shorter the time taken for completing one cycle of the system.

Improved tensile strength in in vivo research has previously showed increased collagen I production in wound healing. This rise could be owing to the pro-angiogenic effect of increased vascular endothelial growth factor and fibroblast growth factor levels. Both growth factors are involved in the wound healing process, namely in the stages of haemostasis, proliferation, and repair, and so influence wound healing. VEGF also controls cell proliferation, differentiation, and migration during angiogenesis. This encourages the creation of new capillaries, allowing for better circulation to the wound site and hence the delivery of critical nutrients and oxygen. The increased expression of certain mediators, such as IL-1 and monocyte Chemo attractant Protein-1, causes VEGF to be stimulated (MCP-1).³

Human and animal's studies have shown increased growth of granulation tissue, increased blood flow,

diminution of the wound area, and regulation of inflammatory response with VAC therapy.⁷ VAC causes wound contraction, stabilization of the wound environment, decreased edema with removal of wound exudates, and micro deformation of cells. These effects allow VAC to accelerate wound healing by virtue of increase blood flow; reduced bacterial load; and improved wound bed preparation for subsequent coverage. The compression of tissue by negative pressure causes tissue hypoxia due to decreases perfusion beneath the foam which stimulates angio - neogenesis, and local vasodilatation due to release of nitric oxide^{8,9,10}

Micro deformation/micro strain of cells due to VAC causes tissue expansion effect with release of growth factors. This tissue expansion effect is due to the differential pressure in the tissues after negative pressure application. The pressure within the cells is positive; while the pressure outside the cells and beneath the dressing is negative. This may lead to expansion of cells, growth of granulation tissue and pulling of wound edges closer to one another reducing wound size. The added beneficial effect of cyclic NPWT as compared to the conventional NPWT is the reduction of pain.

CONCLUSION

Cyclic application of “negative pressure” results in a superior local enhancement of cutaneous microcirculation with regards to blood flow and consecutive tissue oxygenation. Beyond that, repeated alterations between different levels of “negative pressure” due to cyclic application represent a greater stimulus for remote conditioning effects, indicating a superior local interaction with the underlying tissue. Hence we were able to manage superficial burns using cyclic NPWT successfully however it needs large scale randomized trials for application in clinical practice.

REFERENCES

1. Argenta LC, Morykwas MJ. Vacuum-assisted closure: a new method for wound control and treatment: clinical experience. *Ann Plast Surg* 1997; 38:563–76 discussion 577.
2. Morykwas MJ, Argenta LC, Shelton-Brown EI, McGuirt W. Vacuum-assisted closure: a new method for wound control and treatment: animal studies and basic foundation. *Ann Plast Surg* 1997; 38:553–62.
3. Glass GE, Nanchahal J. The methodology of negative pressure wound therapy: separating fact from fiction. *J Plast Reconstr Aesthet Surg.* (2012) 65:989– 1001.
4. Kairinos N, Voogd AM, Botha PH, Kotze T, Kahn D, Hudson DA, et al. Negative-pressure wound therapy II: negative-pressure wound therapy and increased perfusion. Just an illusion? *Plast Reconstr Surg.* (2009) 123:601– 12.
5. Borgquist O, Ingemansson R, Malmjö M. Wound edge microvascular blood flow during negative-pressure wound therapy: examining the effects of pressures from -10 to -175 mmHg. *Plast Reconstr Surg.* (2010) 125:502– 9.
6. Kairinos N, McKune A, Solomons M, Hudson DA, Kahn D. The flaws of laser Doppler in negative-pressure wound therapy research. *Wound Repair Regen.* (2014) 22:424–9.
7. Argenta LC, Morykwas MJ. Vacuum-assisted closure: a new method for wound control and treatment: clinical experience. *Ann Plast Surg* 1997; 38:563–76 discussion 577.
8. Timmers MS, Le Cessie S, Banwell P, Jukema GN. The effects of varying degrees of pressure delivered by negative-pressure wound therapy on skin perfusion. *Ann Plast Surg* 2005; 55:665–71.
9. Saxena V, Hwang CW, Huang S, Eichbaum Q, Ingber D, Orgill DP. Vacuum assisted closure: micro deformations of wounds and cell proliferation. *Plast Reconstr Surg.* 2004; 114:1086e1098.
10. Wilkes RP, McNulty AK, Feeley TD, Schmidt MA, Kieswetter K. Bioreactor for application of sub atmospheric pressure to three-dimensional cell culture. *Tissue Eng.* 2007; 13:3003e3010.
11. Wound Bed Preparation Facts. Copyright 2022 wound source and HMP Global. www.woundsource.com/practice-accelerator.