

Terrible Triad of Elbow

Ravi Patil¹, Halesh B², Shivaprasanna Vastrad³, S.S. Ghatawalimath⁴,
R.B. Uppin⁵, Aditya Pratap⁶, Sarath Chandra Rellu⁷

How to cite this article:

Ravi Patil, Halesh B, Shivaprasanna Vastrad, *et al.* Terrible Triad of Elbow. Jr. Orth. Edu. 2024;10(2):51-53.

Abstract

The terrible triad of elbow, initially named by Hotchkiss, is a combination of dislocation of elbow, along with the fracture of radial head and coronoid process. The management of such injuries is to restore the stabilizing bony structures of the elbow, if not treated appropriately can lead to stiffness, post-traumatic arthritis and pain. So, the sequence of fixation is mobilization of the radial head fragments and fixation of coronoid fracture, fixation or replacement of radial head or neck fracture, and reattachment of the Lateral Collateral Ligament origin to lateral epicondyle. We are reporting one such case, of a male of 50 years, and have discussed mechanism of injury, clinical presentation, management and prognosis.

Keywords: Dislocation; Elbow; Fracture; Radius; Coronoid.

INTRODUCTION

The Terrible triad injury is often caused by a fall onto an outstretched hand. A posteriorly directed force results from a fall on an extended elbow, which levers the ulna out of trochlea. Subsequently, the anterior capsule and collateral ligaments

undergo increased tension and eventually fail.¹ The diagnosis can be made with plain radiographs. CT studies are helpful for surgical planning. Treatment is generally Open Reduction & Internal Fixation versus Radial Head Arthroplasty, Lateral Collateral Ligament reconstruction, Coronoid open reduction & fixation and possible Medial Collateral ligament reconstruction.²

CASE REPORT

A 50 years old male patient came to casualty of Vijay Ortho & Trauma Centre, following a fall from height of 10 feet on an outstretched hand, complaining of pain, swelling, clicking and locking with elbow in extension. On examination, patient had varus / valgus instability, deformity of elbow, three point triangle i.e., tip of olecranon process, medial & lateral epicondyle disrupted, restricted supination and pronation, diffuse tenderness and severe swelling around elbow with no distal

Author Affiliation: ¹⁻⁴Senior Consultant, ⁵Professor & Senior Consultant, Department of Orthopedics, Vijay Hospital & Trauma Centre, Belgaum 590001, ^{6,7}Post Graduate, Department of Orthopaedics, Jawaharlal Nehru Medical College, Belagavi 590010, Karnataka, India.

Corresponding Author: Sarath Chandra Rellu, Post Graduate, Department of orthopaedics, Jawaharlal Nehru Medical Belagavi 590010, Karnataka, India.

E-mail: sarathkrishnafriends@gmail.com

Received on: 12.06.2024

Accepted on: 22.07.2024



This work is licensed under a Creative Commons
Attribution-NonCommercial-ShareAlike 4.0.

neurovascular deficits. Plain radiographs showed Ulnohumeral & Radiocapitular dislocation, Coronoid fracture, and Neck of Radius fracture. Initially, closed reduction of elbow joint was performed. After one week, Open Radial Head Arthroplasty, Lateral Collateral Ligament Reconstruction and Coronoid fracture fixation

done with suture anchor by making hole in upper end of ulna. The elbow was then immobilized in an above elbow slab for four weeks, followed by active and then passive mobilization. Patient got almost full flexion and extension at the elbow joint and returned to his job after 3 months.



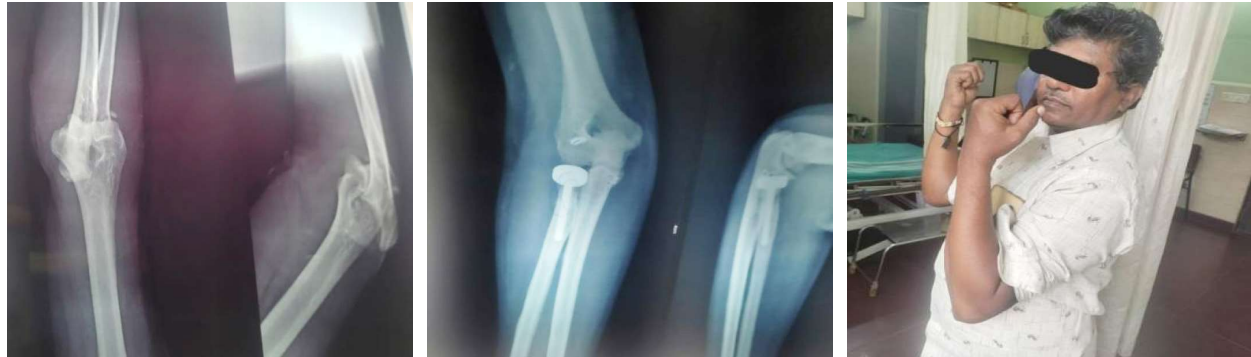

Fig. 1 & 2: Pre-operative and immediate Post-operative X-Ray of Elbow joint respectively (both in Anteroposterior and Lateral views); 3. Clinical picture at 3 months follow-up

DISCUSSION

The pathophysiology is fall onto a supinated forearm and extended arm, which results in a combination of valgus, axial and posterolateral rotatory forces, which produce posterolateral dislocation.³

Pathoanatomy: Structures of the elbow fail from medial to lateral i.e., firstly, the Lateral Collateral Ligament is disrupted, anterior capsule injured next and lastly, a possible Medial Collateral Ligament disruption.⁴

Anatomy: Radial head is the primary restraint to Posterolateral rotatory instability (PLRI) and secondary valgus stabilizer. During the forearm in neutral rotation, there is absence of cartilage in the lateral portion of articular margin, roughly between radial styloid and lister's tubercle. An anterior and varus buttress is provided by the coronoid process, to the ulnohumeral joint and it also resists the posterior subluxation beyond 30 degrees of flexion.⁵ There is typically some anterior capsule attached to the fracture fragment. Medial Collateral Ligament consists of three components i.e. Anterior bundle, which is most important for stability, acts as a restraint to valgus and posteromedial rotatory instability, and inserts 18.4 mm dorsal to tip of Coronoid on the Sublime tubercle⁶ (Anteromedial aspect of coronoid); Posterior bundle; and Transverse ligament.⁷ Lateral Collateral Ligament is also the primary restraint to PLRI, inserts on

superior crest, distal to lesser sigmoid notch, and is usually avulsed off the lateral epicondyle during an injury.⁸

Presentation

Patient came with complaints of pain, swelling, clicking and locking with elbow in extension. Physical examination showed possible varus/valgus instability. Distal radioulnar joint must also be evaluated for possible Essex-Lopresti injury.

CONCLUSION

Terrible triad injury historically has poor outcomes, secondary to persistent instability, stiffness and arthrosis. In an attempt to quickly move through a thorough examination of the extremities, a high index of suspicion should be maintained clinically, with plans to seek relevant imaging studies to arrive at an accurate diagnosis and further, proceed to early and adequate treatment. In our case, the patient had functionally full range of painless movements of elbow, without arthrosis.

REFERENCES

1. Ramz ZJuanos Carbons J, jennart H. Terrible triad of elbow with an ipsilateral Essex Lopresti Injury: Case report. J. Surg Case Rep. 2020, Jun:2020(6) raja 103, IPMC free article (PubMed)

2. S. W. O'Driscoll, J.B jupiter, GJ King RN, Hotchkiss, B. F. More. The Unstable Elbow. J.Bone Joint. Am. 82 pp: 724-738
3. B. F. Morrey. Complex Instability of the Elbow. J.Bone Joint Surg. Am. 79(1997) pp: 460-469
4. A. D. Armstrong, The terrible triad of the Elbow. Curr.open.orthop, 16(2005) pp: 267-270
5. D. Ring, J. B. Jupiter J Zilber. Posterior dislocation of the elbow with fractures of the radial head and coronoid. J.Bone Joint Surg. Am. 84(2002) pp: 547-551
6. M. D. Mokee, EH Schernitsch, Salo SW, O'Driscoll. The pathoanatomy of lateral ligamentous disruption in Complex elbow instability. J. Shoulder Elbow Surg. 12(2003) pp: 391-396
7. T. K. Cobb, B. F. Morrey. Use of distraction arthroplasty in unstable fracture dislocation of the Elbow. Clin. Orthop, 312(1995) pp: 201-210
8. S. Kamineni H Hirahara, P Neale. SW, O'Driscoll KN, B. F. Morrey. Effectiveness of the lateral unilateral dynamic external fixator after elbow ligaments injury. J. Bone x Joint. Am. 89 (2007) pp: 1802-1809

