# An Unusual Cause of Liver Abscess

# Viswanath Reddy Donapati<sup>1</sup>, TLVD Prasad Babu<sup>2</sup>

#### How to cite this article:

Viswanath Reddy Donapati, TLVD Prasad Babu/An Unusual Cause of Liver Abscess/RFP Gastroenterology International. 2023;8(1):27-30.

## **Abstract**

*Introduction:* Liver abscess is an infectious space occupying lesion in liver parenchyma. It could be pyogenic or amoebic in origin. The most common source is biliary followed by abdominal infection and hematogenous spread. We describe a patient with liver abscess caused by a fish bone which penetrated into liver capsule through the gastric wall.

*Methods*: A 65 year old male presented with history of fever and mild abdominal discomfort. He was evaluated and was found to have a liver lesion on ultrasonography. Triphasic CECT scan abdomen revealed a liver abscess in segment 4 with hyper dense linear material within. Ultrasound had missed out foreign body within the abscess. On probing, there was history of fish bone ingestion a month earlier. Endoscopy did not reveal any gastric lesion or breach in mucosa. He was given antibiotics and taken up for surgery. Laparoscopic liver abscess drainage was done and foreign body- fish bone was noted within the abscess. Patient improved clinically and was doing well on follow up.

*Conclusion:* Liver abscess due to fish bone penetrating liver capsule through stomach is very rare. The transgastric penetration of foreign body should be kept in mind whenever there is unusual cause of liver abscess with foreign body within. CECT abdomen may be more helpful than an ultrasound abdomen.

**Keywords:** Liver abscess; Fish bone; Transgastric penetration; Triphasic CECT abdomen; Laparoscopic drainage.

# INTRODUCTION

Liver abscess is infectious space occupying lesion in liver parenchyma. It could be Pyogenic or Amebic origin. The most common source is biliary

**Author Affiliation:** <sup>1</sup>Professor & Consultant, Department of Medical Gastroenterology; <sup>2</sup>Professor & Consultant, Department of Surgical Gastroenterology, Yashoda Hospital, Secunderabad 500003, Telangana, India.

Corresponding Author: Viswanath Reddy Donapati, Professor & Consultant, Consultant Department of Medical Gastroenterology, Yashoda Hospital, Secunderabad 500003, Telangana, India.

E-mail: viswanathdr@yahoo.com

**Received on:** 12.07.2023 **Accepted on:** 30.08.2023

followed by abdominal infection and hematogenous spread. We describe a patient with liver abscess caused by a fish bone which penetrated into liver capsule through gastric wall.

# CASE DETAILS

65 year old male presented with history of fever and mild abdominal discomfort. He was evaluated and was found to have a hypoechoic liver lesion on ultrasonography. Triphasic CECT abdomen revealed a liver abscess in segment 4 with hyperdense linear material within. On probing, there was history of intake of fish bone a month earlier. Endoscopy did not reveal any gastric lesion or breach in mucosa.

He was given antibiotics and taken up for surgery. Laparoscopic Liver abscess drainage and a foreign body -3.5 cm fish bone was noted within the abscess, which was removed. Patient improved clinically and was doing fine on follow up.

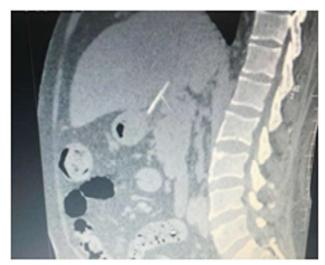

Fig. 1: Linear density in Liver

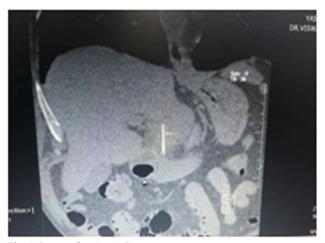

Fig. 2: Linear density in Liver

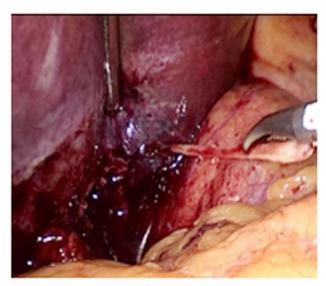

Fig. 3: Laparoscopic removal

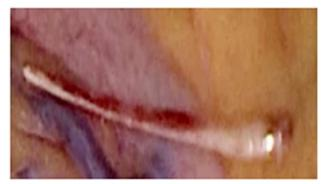

Fig. 4: Fish bone

# DISCUSSION

Liver abscess is the most common visceral abscess which is actually an infectious space occupying lesion in liver parenchyma.1 It could be Pyogenic or Amebic origin. The most common source is biliary followed by abdominal infection and hematogenous spread from bacteremia or infective endocarditis. In tropical countries, Amebic liver abscess is the more common variety found. Some rare causes of Liver abscess include Melioidosis, Tuberculosis, penetrating trauma and surgery related. Risk factors include diabetes mellitus, underlying hepatobiliary like gall stone disease, pancreatic disease, liver transplant, and regular use of proton pump inhibitors. Immunocompromised patients like HIV, Chronic Granulomatous Disease are also prone to develop Liver abscess.<sup>2,3,7-9</sup> East Asians may develop Klebsiella pneumonia related primary invasive liver abscesses. There is another unique feature about liver abscesses caused by K. Pneumoniae which appear to have a stronger association with colorectal cancer. 10,11 Most pyogenic liver abscesses are polymicrobial; mixed enteric facultative and anaerobic species are the most common pathogens. Anaerobes are probably under reported.2

Our case was unique in terms of the cause of Liver abscess was fish bone which penetrated gastric wall and migrated into Liver and caused it.<sup>12, 21-25</sup>

The clinical presentation of liver abscess is similar in all types Fever, pain abdomen and hepatomegaly with or without jaundice. Nausea, anorexia, malaise may be associated.<sup>2,14</sup> Abdominal tenderness in right upper quadrant, hepatomegaly, intercostal tenderness, or jaundice may be noted. Presentation can be with septic shock or peritonitis if there occurs a free rupture of abscess. Leukocytosis and Liver function test abnormalities may be noted. Imaging will clinch the diagnosis.<sup>15</sup>

CT abdomen is more sensitive than ultrasound abdomen in diagnosing liver abscess. 16-18 The

mainstay of treatment is Antibiotics combined with drainage of abscess. Oral or parenteral antibiotics for 4-6 weeks is recommended.<sup>2,3,13</sup> Traditionally, percutaneous drainage of liver abscess is done in cases with features of impending rupture or left lobe abscess or not improving clinically with conservative management for 72 hours.<sup>19</sup> If complicated course like ruptured abscess, then surgical management is indicated. There are less than 53 case reports of fish bone related Liver abscesses reported in literature.<sup>12,21-25</sup>

Our case was given antibiotics and later underwent Laparoscopy, drainage of the abscess and removal of the fish bone. Patient recovered well and had a good outcome. Proper imaging guided us in diagnosing the condition. Ultrasound had missed out on the foreign body inside the abscess which was clearly visualised on the CT scan.

# **CONCLUSION**

Liver abscess due to fish bone penetrating liver capsule through stomach is very rare. The pathophysiology should be kept in mind and proper contrast enhanced CT scan of abdomen needs to be done to look for foreign body in abscess, whenever there is no obvious predisposing factor or unsatisfactory response to treatment.

# REFERENCES

- Altemeier WA, Culbertson WR, Fullen WD, Shook CD. Intra-abdominal abscesses. Am J Surg 1973; 125:70.
- 2. Huang CJ, Pitt HA, Lipsett PA, et al. Pyogenic hepatic abscess. Changing trends over 42 years. Ann Surg 1996; 223:600.
- 3. Mohsen AH, Green ST, Read RC, McKendrick MW. Liver abscess in adults: ten years experience in a UK centre. QIM 2002; 95:797.
- 4. Kaplan GG, Gregson DB, Laupland KB. Population-based study of the epidemiology of and the risk factors for pyogenic liver abscess. Clin Gastroenterol Hepatol 2004; 2:1032.
- 5. Tsai FC, Huang YT, Chang LY, Wang JT. Pyogenic liver abscess as endemic disease, Taiwan. Emerg Infect Dis 2008; 14:1592.
- 6. Tian LT, Yao K, Zhang XY, et al. Liver abscesses in adult patients with and without diabetes mellitus: an analysis of the clinical characteristics, features of the causative pathogens, outcomes and predictors of fatality: a report based on a large population, retrospective study in China. Clin Microbiol Infect 2012; 18:E314.
- 7. Chan KS, Chen CM, Cheng KC, et al. Pyogenic liver

- abscess: a retrospective analysis of 107 patients during a 3-year period. Jpn J Infect Dis 2005; 58:366.
- 8. Thomsen RW, Jepsen P, Sørensen HT. Diabetes mellitus and pyogenic liver abscess: risk and prognosis. Clin Infect Dis 2007; 44:1194.
- Lin HF, Liao KF, Chang CM, et al. Correlation between proton pump inhibitors and risk of pyogenic liver abscess. Eur J Clin Pharmacol 2017; 73:1019.
- 10. Kao WY, Hwang CY, Chang YT, *et al.* Cancer risk in patients with pyogenic liver abscess: a nationwide cohort study. Aliment Pharmacol Ther 2012; 36:467.
- 11. Prevalence of colorectal cancer in cryptogenic pyogenic liver abscess patients. Do they need screening colonoscopy? A systematic review and meta-analysis.; Mohan BP, Meyyur Aravamudan V, Khan SR, Chandan S, Ponnada S, Asokkumar R, Navaneethan U, Adler DG; Dig Liver Dis. 2019; 51(12):1641. Epub 2019 Oct 8.
- Liver abscess caused by ingestion of fishbone: A case report; Jiangfa Li, MM, Daokang Zhao, MM, Liping Lei, MM, Longmiao Zhang, BD, Yaqun Yu, MM and Qian Chen, MM; Medicine (Baltimore). 2019 Aug; 98(34): e16835;2019 Aug 23. doi: 10.1097/MD.0000000000016835.
- 13. Hepatic abscess: changes in clinical, bacteriologic and therapeutic aspects. Rubin RH, Swartz MN, Malt R; Am J Med. 1974;57(4):601.
- Pyogenic liver abscess: recent trends in etiology and mortality. Rahimian J, Wilson T, Oram V, Holzman; Clin Infect Dis. 2004;39(11):1654.
- Zaleznik, DF, Kasper, DL. Intra-abdominal abscesses. In: Gastrointestinal Infections: Diagnosis and Management, Lamont, JT (Ed), Marcel Dekker, New York 1997. p.397.
- 16. Halvorsen RA, Korobkin M, Foster WL, *et al.* The variable CT appearance of hepatic abscesses. AJR Am J Roentgenol 1984; 142:941.
- 17. Lin AC, Yeh DY, Hsu YH, *et al*. Diagnosis of pyogenic liver abscess by abdominal ultrasonography in the emergency department. Emerg Med J 2009; 26:273.
- Multimodality Imaging of Liver Infections: Differential Diagnosis and Potential Pitfalls. Bächler P, Baladron MJ, Menias C, Beddings I, Loch R, Zalaquett E, Vargas M, Connolly S, Bhalla S, HueteÁ; Radiographics. 2016;36(4):1001. Epub 2016 May 27.
- 19. Prospective randomized comparative study of percutaneous catheter drainage and percutaneous needle aspiration in the treatment of liver abscess. Ahmed M, Alam J, Hussain S, Aslam M; ANZ J Surg. 2021;91(3):E86. Epub 2020 Nov 26.
- 20. Efficacy of laparoscopic surgery in the treatment of hepatic abscess: A systematic review and meta-analysis. Ndong A, Tendeng JN, Diallo AC, Dieye A, Diao ML, Diallo S, Diop S, Diallo MK, Diedhiou M, Fall ML, Ma Nyemb PM, Konatél: Ann Med

- Surg (Lond). 2022;75:103308. Epub 2022 Jan 31.
- 21. Large hepatic abscess caused by fish bone; Sandeep H. Venkatesh, and Sarat K. Sanamandra, Saudi Med J. 2015 Jul; 36(7): 878–879. doi: 10.15537/smj.2015.7.11779.
- 22. Bekki, T., Fujikuni, N., Tanabe, K. *et al.* Liver abscess caused by fish bone perforation of stomach wall treated by laparoscopic surgery: a case report. *surg case rep* 5, 79 (2019). https://doi.org/10.1186/s40792-019-0639-0.
- 23. Niamh Grayson and others, Liver abscess secondary to fishbone ingestion: case report and review of the literature, *Journal of Surgical Case Reports*, Volume 2022, Issue 2, February 2022, rjac026.
- 24. Fish bone migration: an unusual cause of liver abscess; *BMJ Case Rep.* 2012; 2012:bcr0920114838; Masoodi, Alsayari. Al Mohaimeed; K Ahmad *et al.*
- Fatal hepatic abscess caused by a fish bone;
  Theodoropoulou A, Roussomoustakaki M,
  Michalodimitrakis MN et al, Lancet. 2002; 359:977.

